



Inflammation interferes with chemoreception in pigs by altering the neuronal layout of the vomeronasal sensory epithelium

Violaine Mechin, Pietro Asproni, Cécile Bienboire-Frosini, Alessandro Cozzi, Camille Chabaud, Sana Arroub, Eva Mainau, Patricia Nagnan-Le Meillour, Patrick Pageat

► To cite this version:

Violaine Mechin, Pietro Asproni, Cécile Bienboire-Frosini, Alessandro Cozzi, Camille Chabaud, et al.. Inflammation interferes with chemoreception in pigs by altering the neuronal layout of the vomeronasal sensory epithelium. *Frontiers in Veterinary Science*, 2022, *Frontiers in Veterinary Science*, 9, 10.3389/fvets.2022.936838 . hal-04470504

HAL Id: hal-04470504

<https://hal.univ-lille.fr/hal-04470504>

Submitted on 21 Feb 2024

HAL is a multi-disciplinary open access archive for the deposit and dissemination of scientific research documents, whether they are published or not. The documents may come from teaching and research institutions in France or abroad, or from public or private research centers.

L'archive ouverte pluridisciplinaire **HAL**, est destinée au dépôt et à la diffusion de documents scientifiques de niveau recherche, publiés ou non, émanant des établissements d'enseignement et de recherche français ou étrangers, des laboratoires publics ou privés.



Distributed under a Creative Commons Attribution 4.0 International License



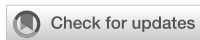

OPEN ACCESS

EDITED BY

Michał Dzieciot,
Wrocław University of Environmental
and Life Sciences, Poland

REVIEWED BY

Archunan Govindaraju,
Bharathidasan University, India
Valeria Grieco,
University of Milan, Italy

*CORRESPONDENCE

Violaine Mechin
v.mechin@group-irsea.com

SPECIALTY SECTION

This article was submitted to
Animal Behavior and Welfare,
a section of the journal
Frontiers in Veterinary Science

RECEIVED 05 May 2022

ACCEPTED 18 August 2022

PUBLISHED 12 September 2022

CITATION

Mechin V, Asproni P,
Bienboire-Frosini C, Cozzi A,
Chabaud C, Arroub S, Mainau E,
Nagnan-Le Meillour P and Pageat P
(2022) Inflammation interferes with
chemoreception in pigs by altering the
neuronal layout of the vomeronasal
sensory epithelium.
Front. Vet. Sci. 9:936838.
doi: 10.3389/fvets.2022.936838

COPYRIGHT

© 2022 Mechin, Asproni,
Bienboire-Frosini, Cozzi, Chabaud,
Arroub, Mainau, Nagnan-Le Meillour
and Pageat. This is an open-access
article distributed under the terms of
the [Creative Commons Attribution
License \(CC BY\)](#). The use, distribution
or reproduction in other forums is
permitted, provided the original
author(s) and the copyright owner(s)
are credited and that the original
publication in this journal is cited, in
accordance with accepted academic
practice. No use, distribution or
reproduction is permitted which does
not comply with these terms.

Inflammation interferes with chemoreception in pigs by altering the neuronal layout of the vomeronasal sensory epithelium

Violaine Mechin^{1*}, Pietro Asproni¹, Cécile Bienboire-Frosini²,
Alessandro Cozzi³, Camille Chabaud², Sana Arroub⁴,
Eva Mainau⁵, Patricia Nagnan-Le Meillour⁶ and Patrick Pageat³

¹Tissue Biology and Chemical Communication Department, IRSEA, Institute of Research in Semiochemistry and Applied Ethology, Apt, France, ²Molecular Biology and Chemical Communication Department, IRSEA, Institute of Research in Semiochemistry and Applied Ethology, Apt, France, ³Research and Education Board, IRSEA, Institute of Research in Semiochemistry and Applied Ethology, Apt, France, ⁴Statistics and Data Management Service, IRSEA, Institute of Research in Semiochemistry and Applied Ethology, Apt, France, ⁵Department of Animal and Food Science, School of Veterinary Science, Universitat Autònoma de Barcelona, Barcelona, Spain, ⁶Univ. Lille, CNRS, INRAE, UGSF - Unité de Glycobiologie Structurale et Fonctionnelle, Lille, France

Chemical communication is widely used by animals to exchange information in their environment, through the emission and detection of semiochemicals to maintain social organization and hierarchical rules in groups. The vomeronasal organ (VNO) is one of the main detectors of these messages, and its inflammation has been linked to behavioral changes because it potentially prevents molecule detection and, consequently, the translation of the signal into action. Our previous study highlighted the link between the intensity of vomeronasal sensory epithelium (VNSE) inflammation, probably induced by farm contaminant exposure, and intraspecific aggression in pigs. The aim of this study was to evaluate the cellular and molecular changes that occur during vomeronasalitis in 76 vomeronasal sensorial epithelia from 38 intensive-farmed pigs. Histology was used to evaluate the condition of each VNO and classify inflammation as healthy, weak, moderate, or strong. These data were compared to the thickness of the sensorial epithelium and the number of type 1 vomeronasal receptor cells using anti-Gαi2 protein immunohistochemistry (IHC) and analysis. The presence of odorant-binding proteins (OBPs) in the areas surrounding the VNO was also analyzed by IHC and compared to inflammation intensity since its role as a molecule transporter to sensory neurons has been well-established. Of the 76 samples, 13 (17%) were healthy, 31 (41%) presented with weak inflammation, and 32 (42%) presented with moderate inflammation. No severe inflammation was observed. Epithelial thickness and the number of Gαi2+ cells were inversely correlated with inflammation intensity (Kruskal-Wallis and ANOVA tests, $p < 0.0001$), while OBP expression in areas around the VNO was increased in inflamed VNO (Kruskal-Wallis test, $p = 0.0094$), regardless of intensity.

This study showed that inflammation was associated with a reduction in the thickness of the sensory epithelium and $G\alpha i2+$ cell number, suggesting that this condition can induce different degrees of neuronal loss. This finding could explain how vomeronasalitis may prevent the correct functioning of chemical communication, leading to social conflict with a potential negative impact on welfare, which is one of the most important challenges in pig farming.

KEYWORDS

vomeronasal organ, inflammation, chemodetection, chemical communication, pig

Introduction

Chemical communication plays a key role in animal life as it ensures the exchange of semiochemical information between subjects of the same or different species. This type of intraspecific or interspecific communication is performed through the exchange of chemical signals in all aspects of animal life, including maternal recognition, reproduction, territorial marking, and predatory/prey recognition (1–3). These chemosignals are composed of molecules of different nature that are released by the emitting animal (through biological fluids or secretions, scent marks, etc.) and are detected by sensory organs, such as the accessory olfactory system, and especially the vomeronasal organ (VNO) (3–5). Also, the main olfactory system is known to attribute excellent olfactory abilities to most mammals as in reproduction or in social responses (6–8) due to a large and organized olfactory structure (9, 10). Concerning the VNO, this tubular and bilateral organ is located in the nasal cavity of most animals and is composed of a non-sensory epithelium (NSE) and a sensory epithelium (vomeronasal sensory epithelium (VNSE)) arranged around a lumen where the environmental air containing semiochemicals transits (11, 12). In most mammals, these molecules are detected by vomeronasal sensory neurons expressing type 1 (V1R) or type 2 (V2R) receptors, distinguishable by their respective coupling with $G\alpha i2$ or $G\alpha o$ proteins in the cytoplasm for further signal transduction (13) and by formyl peptide receptors (FPRs) supposed of acting as chemosensory receptors in the mouse VNO (14).

The key role of this organ in animal life has been ascertained by investigating behavioral modifications after induced VNO changes, which can provoke alterations in

social, maternal, or sexual behaviors in different species (15–19). Asproni and colleagues revealed that the presence of VNO spontaneous inflammation (vomeronasalitis) was also associated with intraspecific aggression in cats (20). This link was recently confirmed in a stable social group of pigs, in which a strong correlation was found between the histological scores of VNO inflammation intensity and the number of skin lesions induced by social fighting (21).

In fact, the animal social structure is composed of a set of behaviors, as in pigs or wild boars, in which a basal level of aggression always exists, even in stable social groups, to ensure hierarchy rules (22). In pigs, signs of aggression are linked to long-term social stress, which impacts their welfare and productivity (23, 24). To date, the link between vomeronasalitis and behavior has been verified (21).

The purpose of the present study was to investigate the cellular changes that occur in the sensory epithelium of the VNO when inflamed to unveil how vomeronasalitis can alter chemical communication capabilities, impacting the behavior of the affected animals, which could also induce a decrease in their welfare.

The repartition of the three types of receptors (V1Rs, V2Rs, and FPRs) has been proven to be highly modified between species (25, 26). In pigs, genomic analyses detected only the presence of functional V1Rs, in contrast to V2Rs and FPRs (27). Similar to that in other species, these results indicate that the V1R gene family is responsible for semiochemical detection in pigs (27).

Histology was used to assess the condition of each VNSE (healthy, weak, or moderate inflammation), which was compared to its thickness since these changes have already been shown in olfactory mucosa inflammation (28, 29). $G\alpha i2$ protein was studied by immunohistochemistry (IHC) to identify V1R expressing cells, the main receptor type in pigs. Finally, the expression of the porcine odorant-binding protein (OBP) was evaluated by IHC, since these small soluble proteins secreted in the mucus are required to permit signal transmission in the receptor cells (30, 31).

Abbreviations: FPR, Formyl Peptide Receptor; $G\alpha i2$, guanine nucleotide-binding protein G (i) subunit alpha-2; $G\alpha o$, guanine nucleotide-binding protein G (o) subunit; H&E, Hematoxylin and Eosin; IHC, Immunohistochemistry; OBP, Odorant-Binding Protein; NSE, Non-Sensory Epithelium; VNO, Vomeronasal Organ; VNSE, Vomeronasal Sensory Epithelium; V1R, Vomeronasal Receptor Type 1; V2R, Vomeronasal Receptor Type 2.

Materials and methods

The VNO samples used in this study were collected from a large project approved by the Institutional Animal Care and Use Committee of the Institute of Agrifood Research and Technology (IRTA) and Generalitat de Catalunya (protocol number 7622).

Animals and sampling procedures

This study included 76 VNOs sampled from 38 6-months-old female pigs ([Landrace × Large White] × Piétrain), corresponding to a population used for porcine VNO in a previous study (21) and to the common age of slaughtering, which allows having a representative image of what happens in a farm pig VNO during its productive cycle. They were maintained in the Institute of Agrifood Research and Technology (IRTA, Monells, Spain) facilities in slatted pens (5 × 2.7 m) with water and food *ad libitum*. At 23 to 27 weeks of age (mean 108.0 ± SD 12.4 kg of body weight), they were exposed to a 90% CO₂ stunner for 3 min before exsanguination. Immediately after death, snouts were collected and immersed in 10% buffered formalin (pH 7.4) until complete tissue fixation.

After their extraction from the nasal cavity, the 76 VNOs were trimmed into 2–3 mm thin sections and dehydrated and paraffin-embedded according to routine histological methods. Sections (3.5 µm thick) were cut and dried overnight at 37°C on SuperFrostPlus™ slides (Cat No. 10149870, Thermo Fisher Scientific, Illkirch, France) before being subjected to histological and immunohistochemical analyses.

Histopathological analysis

Each VNO was stained with hematoxylin and eosin (H&E, BioOptica, Milan, Italy) to classify VNSE inflammation intensity on a scale from 0 to 3 (0 = absence of any sign of inflammation: healthy epithelium, 1 = weak inflammation; 2 = moderate inflammation, 3 = strong inflammation), as previously reported (21).

Hematoxylin and eosin (H&E)-stained sections were also used to measure the VNSE thickness. Microscopical pictures were taken with the microscope EVOS® FL Auto Imaging System (Thermo Fisher Scientific, Illkirch, France) and its software and measurements were obtained with the software Image J (US National Institute of Health, MD, USA) (32) on five different parts of the VNSE, starting from the basement membrane to the top of the knobs, as described in previous studies focused on mouse olfactory mucosa inflammation (33). These measurements were repeated on three different representative sections of each VNO to obtain a mean value ($N = 15$), which is considered the definitive VNSE thickness,

expressed in micrometers. The VNSE thickness measurement of the five parts follow the scheme illustrated in Figure 1.

Immunohistochemical analysis

After deparaffinization and rehydration, VNO sections were subjected to microwave antigen retrieval in 0.1 M citrate buffer pH 6 solution (Cat No. F/T0050; DiaPath SpA, Martinengo, Italy) at 560 W for 3 min and 30 s, followed by 15 min at 210 W. Endogenous peroxidase blocking was performed using 100 µl of peroxidase blocking solution (Cat No. ACA500; Scytek, Logan, UT, USA) for 30 min. The sections were rinsed and incubated for 1 h at room temperature with the primary antibodies. Anti-Gαi2 antibody (rabbit polyclonal, Cat No. sc-7276; Santa Cruz Biotechnologies, Dallas, TX, USA) was diluted at 1:200, and anti-porcine OBP [rabbit polyclonal, provided by Dr P. Nagnan-Le Meillour's laboratory (30)] was diluted at a ration of 1:10,000. IHC anti-Gαi2 protein was performed to identify and count V1Rs expressing neurons in the VNSE, and IHC was performed to identify the presence of OBP in the area surrounding the VNO. The slides were rinsed in Tris-Buffered-Saline (TBS)–Tween 1:100 and incubated with a secondary biotinylated anti-rabbit antibody (Cat No. T/ABE125; UltraTek, ScyTek Laboratories, Logan, UT, USA) for 10 min at room temperature. Finally, streptavidin-peroxidase (Cat No. 12694067, Invitrogen, Carlsbad, CA, USA) was applied to the slides for 10 min, and visualization was performed using 3,3'-diaminobenzidine tetrahydrochloride (ImmPACT® DAB Peroxidase Substrate, Cat No. SK4105; Vector Laboratories, Burlingame, CA, USA) and counterstained with hematoxylin for 2 min. The tissues were dehydrated, cleared in xylene, and mounted. As a negative control, the primary antibodies were replaced with non-immune rabbit serum.

Slides were observed using the EVOS® FL Auto Imaging System (Thermo Fisher Scientific, Illkirch, France) and images were obtained for further analysis. Concerning the Gαi2 protein investigation, IHC-positive cells were counted with ImageJ® software on the total surface of the VNSE and were then converted to a number of positive cells per 1 mm² of VNSE.

Odorant-binding protein (OBP) positivity was obtained using ImageJ® software and its color deconvolution plugin to measure stained pixels corresponding to the presence of OBP in the total VNO section. We obtained a measure expressed as the percentage of positivity in the entire VNO soft tissue of each sample.

Statistical analysis

Data were analyzed using the Statistical Analysis System (SAS 9.4 software© 2002–2012; SAS Institute Inc., Cary, NC, USA). The significance threshold was set at 5%.

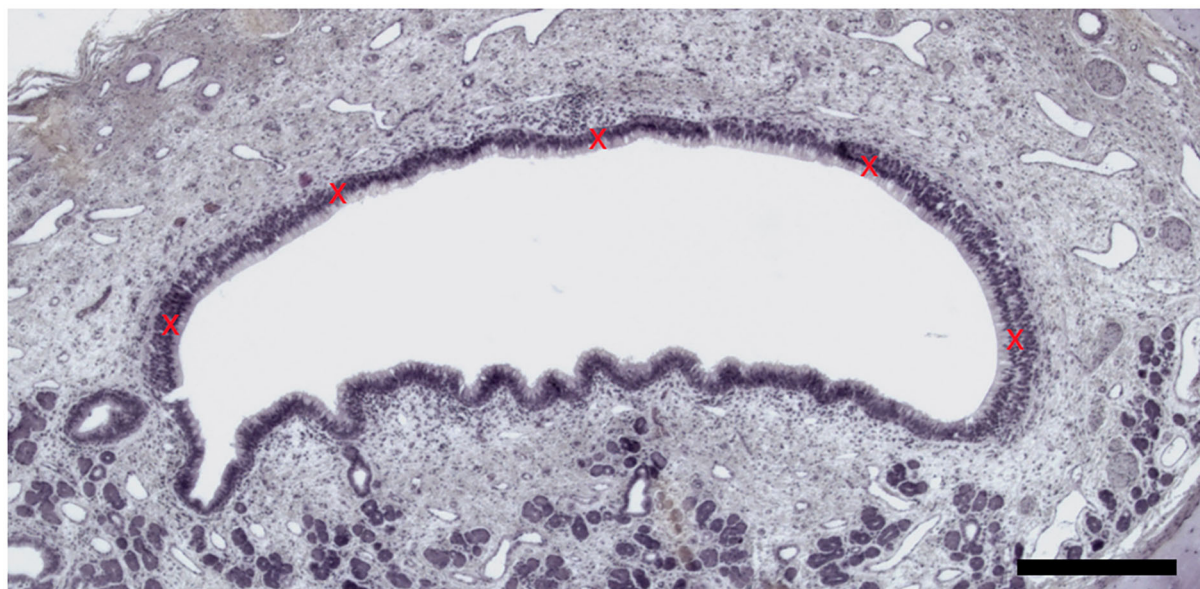

FIGURE 1

Vomeran sensory epithelium thickness measurement. Five measures (red crosses) were taken by VNSE. (Hematoxylin and eosin (H&E) staining, Objective x10, Scale bar 100 μ m).

Each VNO was analyzed individually and classified according to the VNSE inflammation score. VNSE thickness, *Gai2*, and OBP protein expression were independently analyzed according to the inflammation score. First, the normality of each parameter was verified using the UNIVARIATE procedure, and second, homoscedasticity was checked using the Global Linear Model (GLM) procedure.

Concerning the VNSE thickness, normality and homoscedasticity were not verified; therefore, a non-parametric alternative Kruskal–Wallis test was used with the NPAR1WAY procedure. Multiple comparisons were obtained by computing the Wilcoxon tests for each pair of modalities of VNSE alteration scores. Bonferroni correction was applied using the MULTTEST procedure to control for type I errors.

For the *Gai2* protein, normality and homoscedasticity were verified, and conditions were satisfied by applying a one-way ANOVA with the GLM procedure. Multiple comparisons were performed using Tukey–Kramer adjustment by adding the LS MEANS statement to the procedure. The correlation between the *Gai2* protein levels and VNSE thickness was explored using the CORR procedure. As normality was not verified for these parameters, a Spearman coefficient (ρ) was used to measure the possible correlation that may exist between them. With regard to the OBP parameter, normality and homoscedasticity were not verified. Consequently, the non-parametric alternative Kruskal–Wallis test was used, followed by the Wilcoxon two-sample test with a Bonferroni correction for multiple comparisons.

Results

Of the 76 VNO samples from 38 intensive-farmed pigs, 13 (17%) were healthy, 31 (41%) presented with weak inflammation, and 32 (42%) had moderate inflammation. No severe inflammation was observed. An inflammatory infiltrate composed of small lymphocytes was observed in the soft tissue above the sensory epithelium. Small quantities of plasma cells and macrophages, such as rare mast cells and non-degenerate neutrophils, were present. Neutrophils were exclusively located in the epithelium. Moderate inflammation presented as inflammatory cells infiltrating the vomeronasal nerves and glands. The descriptive data for all the parameters are shown in Table 1.

Thickness of the epithelium

The thickness of the sensory epithelium was compared with the degree of inflammation. A significant effect of the VNSE inflammation score was observed ($DF = 2$; $\chi^2 = 31.39$; $p < 0.0001$; Kruskal–Wallis test). The multiple comparisons after the Bonferroni correction showed a significant decrease in thickness when the VNSE inflammation intensity was increased, between those that were healthy and those that were weakly inflamed ($p = 0.0003$); between those that were healthy and those that were moderately inflamed ($p = 0.0003$); and between those that were

TABLE 1 Mean, standard deviation (STD DEV), standard error (SE), and median (MED) of epithelium thickness, Gαi2+ cells, porcine odorant binding protein (OBP) according to the vomeronasal organ (VNO) inflammation score as 0 = absence; 1 = weak; 2 = moderate; 3 = strong inflammation.

	VNO inflammation	N	MEAN	STD DEV	SE	MED
Epithelium thickness (μm)	0	13	93.30	5.91	1.64	91.85
	1	31	74.16	12.87	2.31	73.01
	2	32	65.22	11.14	1.97	61.32
Gαi2+ cells (nb/mm ²)	0	13	802.38	98.01	27.18	796.00
	1	31	485.65	107.95	19.39	477.00
	2	32	358.00	145.45	27.71	347.50
OBP (% positivity)	0	13	0.95	0.37	0.10	0.87
	1	31	7.02	7.07	1.27	5.39
	2	32	6.44	6.36	1.12	3.94

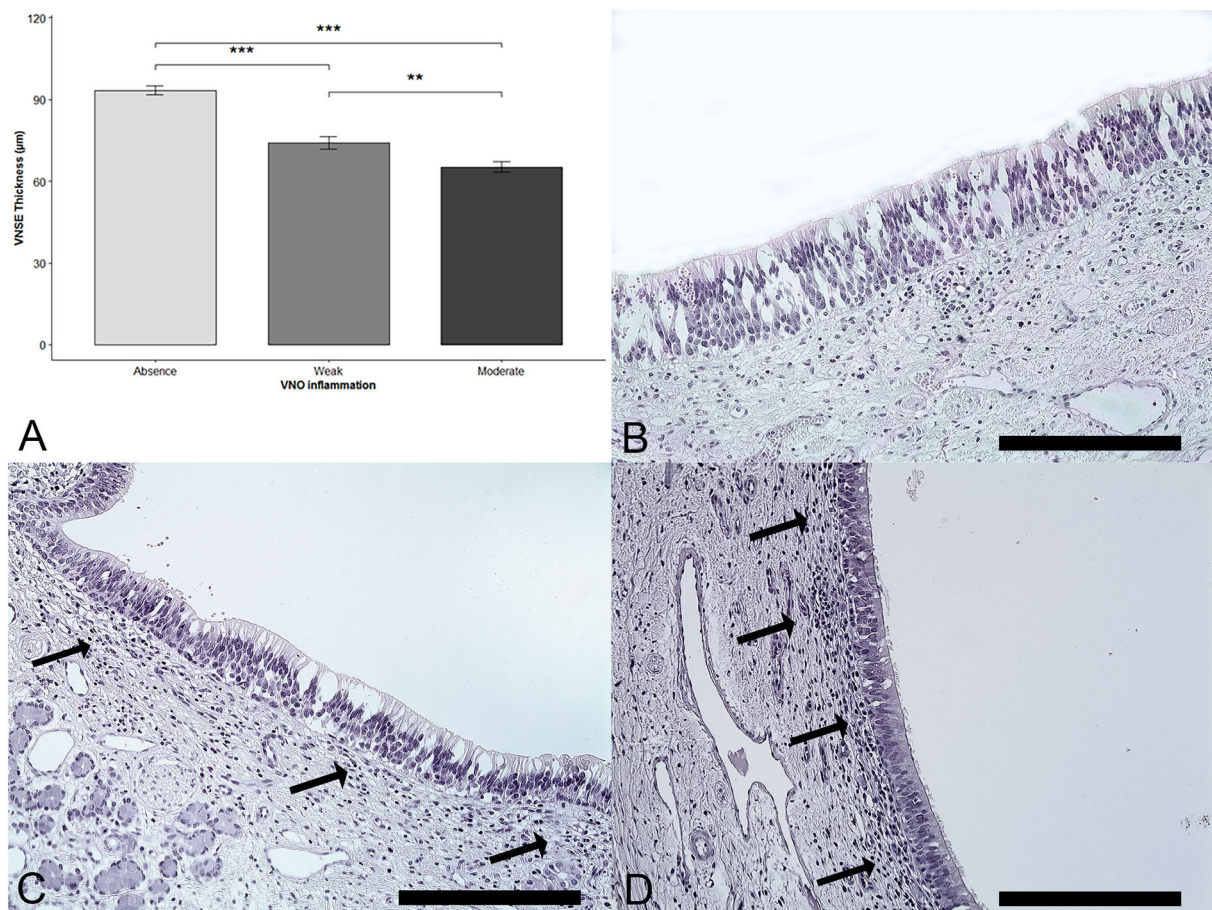

FIGURE 2

Vomeranasal sensory epithelium (VNSE) thickness decreases with inflammation intensity. Hematoxylin and eosin (H&E) staining was used to measure the thickness. **(A)** VNSE thickness according to the vomeronasal organ inflammation. Data are expressed in μm and shown as the mean ± SD (** = $p < 0.01$; *** = $p < 0.001$). **(B)** Healthy epithelium, score = 0, **(C)** Weak inflammation, score = 1: few lymphocytes were found under the epithelium (black arrows). **(D)** Moderate inflammation, score = 2: denser inflammatory infiltrate mainly composed of lymphocytes was found above the VNSE (black arrows). (Objective x20, Scale bars 200 μm).

weakly and those that were moderately inflamed ($p = 0.0033$) (Figure 2).

Quantity of Gαi2+ cells

Statistical analyses showed that, when the epithelium was inflamed, the number of Gαi2+ cells was significantly reduced ($DF = 2$; Fisher Test (F) = 59.46; $p < 0.0001$; one-way ANOVA). Multiple comparisons revealed a significant difference between the VNSE scores of 0 and 1, between the VNSE scores of 0 and 2 ($p < 0.0001$ each), and between the scores of 1 and 2 ($p = 0.0003$), as presented in Figure 3.

A moderate positive correlation between the thickness and quantity of Gαi2 protein expression was observed ($\rho = 0.62$, $p < 0.0001$; Spearman's test).

Odorant-binding protein

Concerning the presence of OBP in the area surrounding VNSE, protein expression was significantly increased when VNSE was inflamed ($DF = 2$; $\chi^2 = 9.34$; $p = 0.0094$; Kruskal–Wallis test). Multiple comparisons (with Wilcoxon two-sample tests) indicated that a difference was obtained between grade 0 and the presence of inflammation in grades 1 and 2 ($p = 0.0135$ each), with no difference between grade 1 and grade 2 ($p = 0.9616$) (Figure 4).

Discussion

Epithelium inflammation has been studied in the human and mouse olfactory epithelium and has been shown to induce a reduction in epithelium thickness and alterations in olfactory capabilities, such as hyposmia and anosmia (28, 29, 34). It occurs because of many factors, including environmental contaminants such as organic dust or natural pollutant gases such as ammonia or hydrogen sulfide (35, 36). Since the sensory epithelium of the VNO is similar to the olfactory epithelium from a morphological and functional point of view (2), we can suppose that the pollutants that induce rhinitis and olfactory mucosa inflammation induce inflammation of the VNO. Furthermore, it is well-known that the concentration of these environmental contaminants increases under intensive farm conditions because of the high animal density (37, 38). However, the impact of environmental contaminants on the occurrence of vomeronasalitis requires further investigation.

Vomeronasalitis has been described in cats and recently in pigs, and in both cases, it was associated with intraspecific aggressive behavior (20, 21). However, there is a lack of data on the cellular and molecular characterization of this pathology. Our study provides more information on this topic, indicating

that vomeronasalitis strongly impacts the VNO epithelium structure, inducing important cellular changes.

Due to the limited information available concerning the analysis of VNO inflammation and because this organ looks like the olfactory mucosa from a histological point of view (2, 3), we compared our results with the literature on olfactory epithelium inflammation (28, 34), which has been more widely studied and found to be in agreement. In fact, our results showed that inflammation of the VNSE induces a reduction in its thickness according to inflammation intensity, confirming what was reported by other studies that showed an association between the reduction of the olfactory epithelium thickness and its inflammation (29, 39). The inflammatory microenvironment composition has been shown to induce apoptosis (40–42) and olfactory mucosa epithelial thickness reduction (34, 43) and could be an aspect that will deserve to be explored to better understand our results.

To verify the impact of vomeronasalitis on neuronal layout, V1R neurons were analyzed immunohistologically. In the VNSE, it is known that the Gαi2 protein plays a major role in communication because it interacts with the V1R in charge of the detection of small organic/volatile molecules. These signals are used in social communication, as in maternal or sexual exchanges, and provide signal transduction, leading to neuronal responses following V1R activation (44–47). Their crucial role is even more important to be explored in this species, since this kind of receptor is, to date, the only one found in pig VNSE. In fact, V2Rs, typically characterized in other species such as rodents and marsupials, coupled with the Gαo protein, have never been observed in pigs and in most ungulates and carnivores (26, 27, 48–51).

Diminution or inhibition of Gαi2 gene expression has been shown to induce behavioral complications in Gαi2 mutant mice, such as modified sexual behaviors or an increase in maternal aggression (47, 52). In this study, we found that, when inflamed, VNSE possesses fewer cells expressing the Gαi2 protein, clearly suggesting a decrease in the number of V1R neurons in VNSE.

In addition to functional organization, the presence of OBPs in the VNO has been proven essential to ensuring semiochemical detection (30, 53–55). These proteins are secreted by the olfactory epithelium glands in high quantities in the nasal mucus (56, 57) and are hypothesized to be odorant transporters that deliver these olfactory molecules to receptors in pigs (58, 59), cows (53), and other mammals (60, 61). The present study showed that, when inflammation was detected in VNSE, regardless of the intensity, the expression of OBP in the surrounding areas was increased. This observation could be explained by the modulatory role of OBP in the inflammatory response proposed by Mitchell et al. (62), as this protein seems to inhibit neutrophil recruitment by inflammatory mediators in the respiratory system (62). Some studies on other species demonstrated OBP compensatory properties on olfactory systems, where different

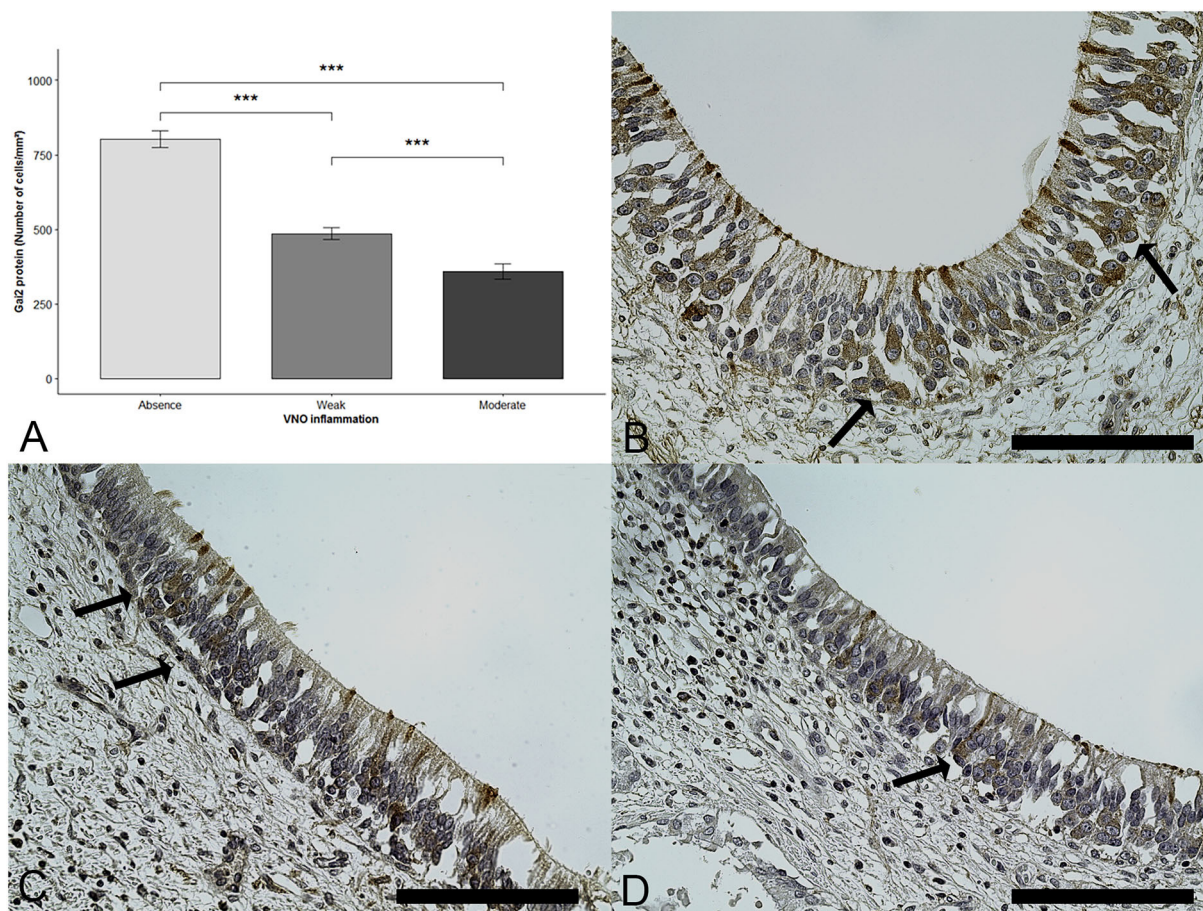

FIGURE 3
Gai2+ cells number decrease with inflammation intensity. Immunohistochemical staining was used to reveal the presence of Gai2 protein (brown staining shown by arrows). (A) Mean and standard error of the Gai2 protein according to the vomeronasal organ inflammation. Data are expressed in number of Gai2+ cells /mm² and shown as the mean \pm SE (***) = $p < 0.001$). (B) Healthy epithelium, score = 0, (C) Weak inflammation, score =1, (D) Moderate inflammation, score =2. (Objective x40, Scale bars 100 μ m).

OBP subtypes have been reported to occur simultaneously (63–65). These kinds of studies should be exploited in the pig species to further analyze the effect of the sensory epithelium damages on the OBP expression and thus on the detection capabilities.

This study allowed us to better characterize vomeronasalitis in pigs and the modifications the condition induces in the VNO. Asproni et al. (21) demonstrated that, when inflammation was present in a pig's VNSE, the animal was more susceptible to aggression by congeners. Our results showed that inflamed VNSE possesses a lower number of neurons responsible for chemoreception. As already shown in the olfactory epithelium, a decreasing number of neurons induces a loss of efficiency such as hyposmia or anosmia (28, 34), driving the authors to suppose that the VNO could also be functionally impacted by this loss of neurons, inducing troubles in pig chemical communication, which is crucial in this species due to its social organization.

Under intensive conditions, the environmental air composition is harmful to the respiratory tract (37, 38) and, thus, potentially to their VNOs. Intraspecific chemical communication is fundamental in animal life, particularly in farm animals, since these animals need to use their communicative skills to better deal with restricted areas and to exchange with other animals. This study highlights the importance of the effects of vomeronasalitis in farm animals, and it can open novel perspectives focused on the limitation of its onset to improve welfare, which is strongly linked to animal behavior and communication.

Conclusion

Our results permit the investigation of the molecular and cellular mechanisms by which inflammation of the VNO alters chemodetection in pigs, potentially contributing to the onset

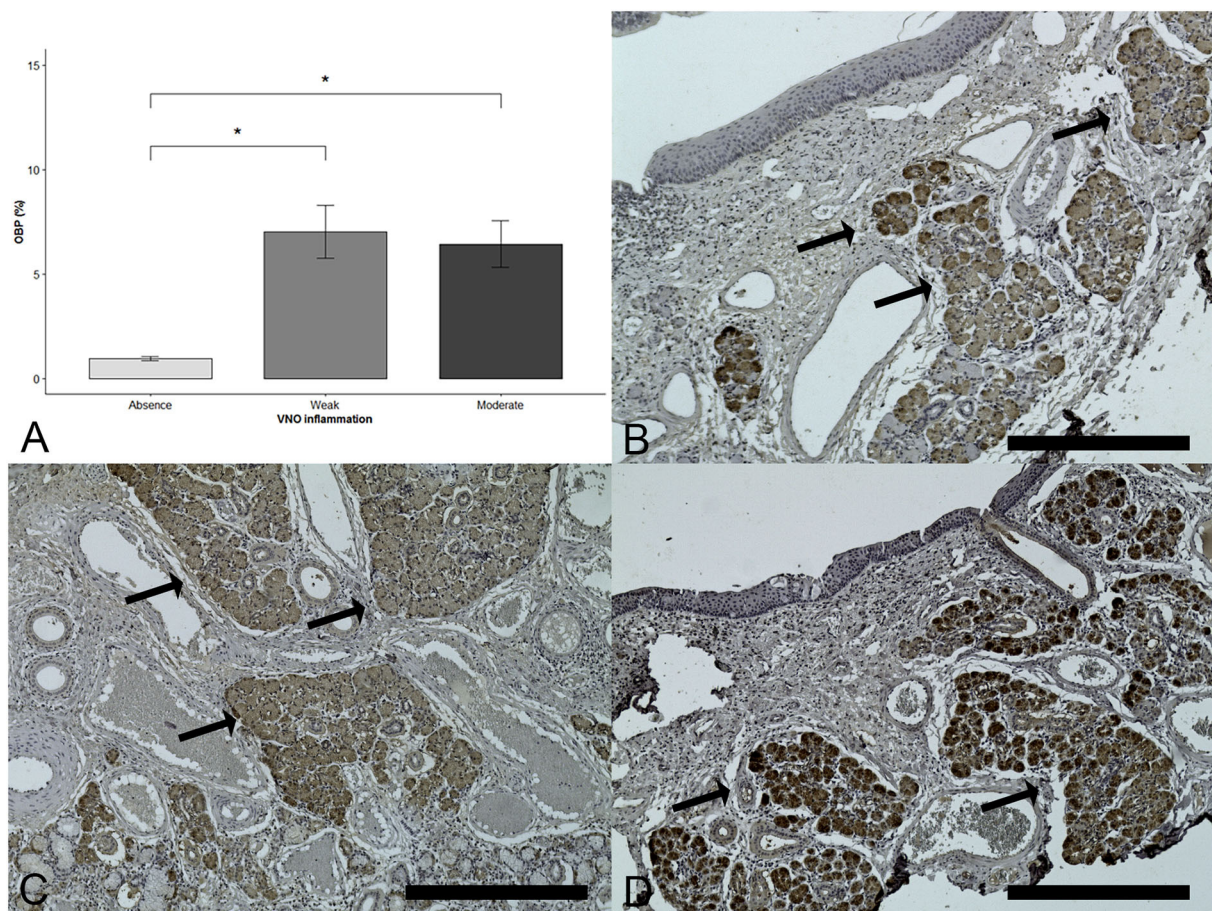

FIGURE 4
Odorant-binding protein (OBP) increases with the presence of inflammation in the vomeronasal sensory epithelium. Immunohistochemical staining was used to reveal the presence of OBP (brown staining shown by arrows). **(A)** Mean of the OBP protein according to the VNO inflammation. Data are expressed in percentages of OBP expression positivity and shown as the mean \pm SD (* = $p < 0.05$). **(B)** Healthy epithelium, score = 0, **(C)** Weak inflammation, score = 1, **(D)** Moderate inflammation, score = 2. (Objective x10, Scale bar 400 μ m).

of aggressive behaviors in the farm pen. In fact, neuronal loss caused by the inflammatory process seems to critically reduce the chemoreceptive capabilities of the affected animals by diminishing the VNSE thickness and decreasing the number of V1R neurons. To the best of our knowledge, this study is the first to characterize the effects of vomeronasalitis on VNO function, paving the way for further in-depth studies on the link between chemoreception, animal pathology, behavior, and welfare.

This study provides new insights into the characterization of VNO inflammation and the mechanisms by which it interferes with chemoreception and animal behavior.

Data availability statement

The raw data supporting the conclusions of this article will be made available by the authors, without undue reservation.

Ethics statement

The animal study was reviewed and approved by Institutional Animal Care and Use Committee of IRTA and Generalitat de Catalunya.

Author contributions

Conceptualization: PA, CB-F, PP, and AC. Methodology: VM, PA, CC, EM, and PN-LM. Validation, writing—original draft preparation, and visualization: VM and PA. Formal analysis and data curation: SA. Investigation: VM, PA, CC, and EM. Resources and funding acquisition: PP. Writing—review and editing: PA, CB-F, AC, PN-LM, PP, and SA. Supervision and project administration: PA. All authors have read and agreed to the published version of the manuscript.

Acknowledgments

We would like to thank the Institute of Food and Agriculture Research and Technology (IRTA) for providing the samples and R. Durairaj for his suggestions.

Conflict of interest

The authors declare that the research was conducted in the absence of any commercial or financial relationships

References

- Chamero P, Leinders-Zufall T, Zufall F. From genes to social communication: molecular sensing by the vomeronasal organ. *Trends Neurosci.* (2012) 35:597–606. doi: 10.1016/j.tins.2012.04.011
- Zancanaro C. Vomeronasal Organ: A Short history of discovery and an account of development and morphology in the mouse. In: Mucignat-Caretta C, editor. *Neurobiology of Chemical Communication*. Boca Raton, FL: CRC Press (2014). p. 285–96. doi: 10.1201/b16511
- Halpern M, Martínez-Marcos A. Structure and function of the vomeronasal system: an update. *Prog Neurobiol.* (2003) 70:245–318. doi: 10.1016/S0301-0082(03)00103-5
- Zufall F, Kelliher KR, Leinders-Zufall T. Pheromone detection by mammalian vomeronasal neurons. *Microsc Res Tech.* (2002) 58:251–60. doi: 10.1002/jemt.10152
- Wyatt TD. Pheromones and animal behavior. *Chemicals.* (2014) 3. 685–700. doi: 10.1017/CBO9781139030748
- Kiyokawa Y, Takeuchi Y, Nishihara M, Mori Y. Main olfactory system mediates social buffering of conditioned fear responses in male rats. *Eur J Neurosci.* (2009) 29:777–85. doi: 10.1111/j.1460-9568.2009.06618.x
- Keller M, Lévy F. The main but not the accessory olfactory system is involved in the processing of socially relevant chemosignals in ungulates. *Front Neuroanat.* (2012) 6:1–8. doi: 10.3389/fnana.2012.00039
- Baum MJ, Cherry JA. Processing by the main olfactory system of chemosignals that facilitate mammalian reproduction. *Horm Behav.* (2015) 68:53–64. doi: 10.1016/j.yhbeh.2014.06.003
- Salazar I, Sánchez Quinteiro P, Lombardero M, Aleman N, Fernández de Trocóniz P. The prenatal maturity of the accessory olfactory bulb in pigs. *Chem Senses.* (2004) 29:3–11. doi: 10.1093/chemse/bjh001
- Brunjes PC, Feldman S, Osterberg SK. The pig olfactory brain: a primer. *Chem Senses.* (2016) 41:415–25. doi: 10.1093/chemse/bjw016
- Brossut R. Pheromones. La communication chimique chez les animaux. 1996. 143 p.
- Salazar I, Quinteiro PS, Cifuentes JM. The soft-tissue components of the vomeronasal organ in pigs, cows, and horses. *Anat Histol Embryol.* (1997) 26:179–86. doi: 10.1111/j.1439-0264.1997.tb00122.x
- Rodríguez I. Vomeronasal Receptors: V1Rs, V2Rs, and FPRs. The detection of odors, tastes, and other chemostimuli. In: *Chemosensory Transduction*. (2016) 3:175–90. doi: 10.1016/B978-0-12-801694-7.00010-X
- Liberles SD, Horowitz LF, Kuang D, Contos JJ, Wilson KL, Siltberg-Liberles J, et al. Formyl peptide receptors are candidate chemosensory receptors in the vomeronasal organ. *Proc Natl Acad Sci U S A.* (2009) 106:9842–7. doi: 10.1073/pnas.0904464106
- Wysocki CJ, Lepri JJ. Consequences of removing the vomeronasal organ. *J Steroid Biochem Mol Biol.* (1991) 39:661–9. doi: 10.1016/0960-0760(91)90265-7
- Pankevich DE, Cherry JA, Baum MJ. Effect of vomeronasal organ removal from male mice on their preference for and neural fos responses to female urinary odors. *Behav Neurosci.* (2006) 120:925–36. doi: 10.1037/0735-7044.120.4.925
- Kiyokawa Y, Kikusui T, Takeuchi Y, Mori Y. Removal of the vomeronasal organ blocks the stress-induced hyperthermia response to alarm pheromone in male rats. *Chem Senses.* (2007) 32:57–64. doi: 10.1093/chemse/bjl036
- Booth K, Katz LS. Role of the vomeronasal organ in neonatal offspring recognition in sheep. *Biol Reprod.* (2000) 63:953–8. doi: 10.1095/biolreprod63.3.953
- Booth KK, Webb EC. Effect of blockage of the ducts of the vomeronasal organ on LH plasma levels during the whitten effect in does. *Vet Med Int.* (2011) 2011:22–4. doi: 10.4061/2011/305468
- Asproni P, Cozzi A, Verin R, Lafont-Lecuelle C, Bienboire-Frosini C, Poli A, et al. Pathology and behavior in feline medicine: investigating the link between vomeronasalitis and aggression. *J Feline Med Surg.* (2016) 18:997–1002. doi: 10.1177/1098612X15606493
- Asproni P, Mainau E, Cozzi A, Carreras R, Bienboire-Frosini C, Teruel E, et al. Is there a link between vomeronasalitis and aggression in stable social groups of female pigs? *Animals.* (2022) 12:1–9. doi: 10.3390/ani12030303
- Turner SP, Roehe R, D'Eath RB, Ison SH, Farish M, Jack MC, et al. Genetic validation of post mixing skin injuries in pigs as an indicator of aggressiveness and the relationship with injuries under more stable social conditions. *J Anim Sci.* (2009) 87:3076–82. doi: 10.2527/jas.2008-1558
- Stookey JM, Gonyou HW. The effects of regrouping on behavioral and production parameters in finishing swine1. *J Anim Sci.* (1994) 72:2804–11. doi: 10.2527/1994.72112804x
- Arey, D. S. ESA. Factors influencing aggression between sows after mixing and the consequences for welfare and production. *Livest Prod Sci.* (1998) 56:61–70. doi: 10.1016/S0301-6226(98)00144-4
- Silva L, Antunes A. Vomeronasal receptors in vertebrates and the evolution of pheromone detection. *Annu Rev Anim Biosci.* (2017) 5:353–70. doi: 10.1146/annurev-animal-022516-022801
- Young JM, Trask BJ. V2R gene families degenerated in primates, dog and cow, but expanded in opossum. *Trends Genet.* (2007) 23:212–5. doi: 10.1016/j.tig.2007.03.004
- Dinka H, Le MT, Ha H, Cho H, Choi M-K, Choi H, et al. Analysis of the vomeronasal receptor repertoire, expression and allelic diversity in swine. *Genomics.* (2016) 107:208–15. doi: 10.1016/j.ygeno.2015.10.003
- Kern RC. Candidate's thesis: chronic sinusitis and anosmia: pathologic changes in the olfactory mucosa. *Laryngoscope.* (2000) 110:1071–7. doi: 10.1097/00005537-200007000-00001
- Lane AP, Turner J, May L, Reed R, A. Genetic model of chronic rhinosinusitis-associated olfactory inflammation reveals reversible functional impairment and dramatic neuroepithelial reorganization. *J Neurosci.* (2010) 30:2324–9. doi: 10.1523/JNEUROSCI.4507-09.2010
- Nagnan-Le Meillour P, Le Danvic C, Brimau F, Chemineau P, Michalski J-C. Phosphorylation of native porcine olfactory binding proteins. *J Chem Ecol.* (2009) 35:752–60. doi: 10.1007/s10886-009-9663-z
- Guiraudie G, Pageat P, Cain AH, Madec I, Nagnan Le Meillour P. Functional characterization of olfactory binding proteins for appeasing compounds and molecular cloning in the vomeronasal organ of pre-pubertal pigs. *Chem Senses.* (2003) 28:609–19. doi: 10.1093/chemse/bjg052
- Schneider CA, Rasband WS, Eliceiri KW, NIH. Image to imageJ: 25 years of image analysis. *Nat Methods.* (2012) 9:671–5. doi: 10.1038/nmeth.2089

that could be construed as a potential conflict of interest.

Publisher's note

All claims expressed in this article are solely those of the authors and do not necessarily represent those of their affiliated organizations, or those of the publisher, the editors and the reviewers. Any product that may be evaluated in this article, or claim that may be made by its manufacturer, is not guaranteed or endorsed by the publisher.

33. Sultan B, May LA, Lane AP. The role of TNF- α in inflammatory olfactory loss. *Laryngoscope*. (2011) 121:2481–6. doi: 10.1002/lary.22190
34. Turner JH, May L, Reed RR, Lane AP. Reversible loss of neuronal marker protein expression in a transgenic mouse model for sinusitis-associated olfactory dysfunction. *Am J Rhinol Allergy*. (2010) 24:192–6. doi: 10.2500/ajra.2010.24.3460
35. Curtis SE, Anderson CR, Simon J, Jensen AH, Day DL, Kelley KW. Effects of aerial ammonia, hydrogen sulfide and swine-house dust on rate of gain and respiratory-tract structure in swine. *J Anim Sci*. (1975) 41:735–9. doi: 10.2527/jas1975.413735x
36. Buckley LA, Jiang XZ, James RA, Morgan KT, Barrow CS. Respiratory tract lesions induced by sensory irritants at the RD50 concentration. *Toxicol Appl Pharmacol*. (1984) 74:417–29. doi: 10.1016/0041-008X(84)90295-3
37. Bruce JM. Ventilation and temperature criteria for pigs. In: Clark JA, editor. *Environmental Aspects of Housing for Animal Production*. Boston: Butterworth (1981). p. 197–216. doi: 10.1016/B978-0-408-10688-7.50018-7
38. HSUS. The Humane Society of the United States. The Welfare of Animals in the Pig Industry [Internet]. Washington (2010). Available online at: <https://www.humanesociety.org/sites/default/files/docs/hsus-report-pig-industry-welfare.pdf>
39. Chen M, Reed RR, Lane AP. Acute inflammation regulates neuroregeneration through the NF- κ B pathway in olfactory epithelium. *Proc Natl Acad Sci*. (2017) 114:8089–94. doi: 10.1073/pnas.1620664114
40. Yousuf A, Ibrahim W, Greening NJ, Brightling CE. T2 biologics for chronic obstructive pulmonary disease. *J Allergy Clin Immunol Pract*. (2019) 7:1405–16. doi: 10.1016/j.jaip.2019.01.036
41. Milenkovic VM, Stanton EH, Nothdurfter C, Rupprecht R, Wetzel CH. The Role of chemokines in the pathophysiology of major depressive disorder. *Int J Mol Sci*. (2019) 20:2283. doi: 10.3390/ijms20092283
42. Needham EJ, Helmy A, Zanier ER, Jones JL, Coles AJ, Menon DK. The immunological response to traumatic brain injury. *J Neuroimmunol*. (2019) 332:112–25. doi: 10.1016/j.jneuroim.2019.04.005
43. Henkin RI, Schmidt L, Velicu I. Interleukin 6 in Hyposmia. *JAMA Otolaryngol Neck Surg*. (2013) 139:728. doi: 10.1001/jamaoto.2013.3392
44. Dulac C, Axel R. A. novel family of genes encoding putative pheromone receptors in mammals. *Cell*. (1995) 83:195–206. doi: 10.1016/0092-8674(95)90161-2
45. Leinders-Zufall T, Lane AP, Puche AC, Ma W, Novotny M V, Shipley MT, et al. Ultrasensitive pheromone detection by mammalian vomeronasal neurons. *Nature*. (2000) 405:792–6. doi: 10.1038/35015572
46. Wyatt TD. Pheromones and signature mixtures: Defining species-wide signals and variable cues for identity in both invertebrates and vertebrates. *J Comp Physiol A Neuroethol Sensory, Neural, Behav Physiol*. (2010) 196:685–700. doi: 10.1007/s00359-010-0564-y
47. Trouillet AC, Keller M, Weiss J, Leinders-Zufall T, Birnbaumer L, Zufall F, et al. Central role of G protein G α 2 and G α 2 + vomeronasal neurons in balancing territorial and infant-directed aggression of male mice. *Proc Natl Acad Sci U S A*. (2019) 116:5135–43. doi: 10.1073/pnas.1821492116
48. Takigami S. Morphological evidence for two types of mammalian vomeronasal system. *Chem Senses*. (2004) 29:301–10. doi: 10.1093/chemse/bjh032
49. Salazar I, Cifuentes JM, Sánchez-Quinteiro P. Morphological and immunohistochemical features of the vomeronasal system in dogs. *Anat Rec Adv Integr Anat Evol Biol*. (2013) 296:146–55. doi: 10.1002/ar.22617
50. Brykczynska U, Tzika AC, Rodríguez I, Milinkovitch MC. Contrasted evolution of the vomeronasal receptor repertoires in mammals and squamate reptiles. *Genome Biol Evol*. (2013) 5:389–401. doi: 10.1093/gbe/evt013
51. Tomiyasu J, Kondoh D, Sakamoto H, Matsumoto N, Sasaki M, Kitamura N, et al. Morphological and histological features of the vomeronasal organ in the brown bear. *J Anat*. (2017) 231:749–57. doi: 10.1111/joa.12673
52. Norlin EM, Gussing F, Berghard A. Vomeronasal phenotype and behavioral alterations in G α 2 mutant mice. *Curr Biol*. (2003) 13:1214–9. doi: 10.1016/S0960-9822(03)00452-4
53. Pelosi P. Odorant-binding proteins. *Crit Rev Biochem Mol Biol*. (1994) 29:199–228. doi: 10.3109/10409239409086801
54. Tegoni M, Pelosi P, Vincent F, Spinelli S, Campanacci V, Grolli S, et al. Mammalian odorant binding proteins. *Biochim Biophys Acta - Protein Struct Mol Enzymol*. (2000) 1482:229–40. doi: 10.1016/S0167-4838(00)00167-9
55. Pelosi P. The role of perireceptor events in vertebrate olfaction. *Cell Mol Life Sci*. (2001) 58:503–9. doi: 10.1007/PL00000875
56. Bignetti E, Cavagioni A, Pelosi P, Persaud KC, Sorbi RT, Tirindelli R. Purification and characterisation of an odorant-binding protein from cow nasal tissue. *Eur J Biochem*. (1985) 149:227–31. doi: 10.1111/j.1432-1033.1985.tb08916.x
57. Pevsner J, Sklar PB, Snyder SH. Odorant-binding protein: localization to nasal glands and secretions. *Proc Natl Acad Sci*. (1986) 83:4942–6. doi: 10.1073/pnas.83.13.4942
58. Le Danvic C, Guiraudie-Capraz G, Abderrahmani D, Zanetta J-P, Nagnan-Le Meillour P. Natural ligands of porcine olfactory binding proteins. *J Chem Ecol*. (2009) 35:741–51. doi: 10.1007/s10886-009-9645-1
59. Dal Monte M, Andreini I, Revoltella R, Pelosi P. Purification and characterization of two odorant-binding proteins from nasal tissue of rabbit and pig. *Comp Biochem Physiol - Part B Biochem*. (1991) 99:445–51. doi: 10.1016/0305-0491(91)90068-O
60. Strotmann J, Breer H. Internalization of odorant-binding proteins into the mouse olfactory epithelium. *Histochem Cell Biol*. (2011) 136:357–69. doi: 10.1007/s00418-011-0850-y
61. Pelosi P, Knoll W. Odorant-binding proteins of mammals. *Biol Rev*. (2022) 97:20–44. doi: 10.1111/brv.12787
62. Mitchell GB, Clark ME, Lu R, Caswell JL. Localization and functional characterization of pulmonary bovine odorant-binding protein. *Vet Pathol*. (2011) 48:1054–60. doi: 10.1177/0300985810381907
63. Lobel D. Identification of a third rat odorant-binding protein (OBP3). *Chem Senses*. (2001) 26:673–80. doi: 10.1093/chemse/26.6.673
64. Lobel D, Marchese S, Krieger J, Pelosi P, Breer H. Subtypes of odorant-binding proteins. Heterologous expression and ligand binding. *Eur J Biochem*. (1998) 254:318–24. doi: 10.1046/j.1432-1327.1998.2540318.x
65. Lobel D. Odorants of different chemical classes interact with distinct odorant binding protein subtypes. *Chem Senses*. (2002) 27:39–44. doi: 10.1093/chemse/27.1.39