



HAL
open science

Intact cord resuscitation in newborns with congenital diaphragmatic hernia: insights from a lamb model.

Baptiste Teillet, F. Manœuvrier, Celine Rougraff, Capucine Besengez, L. Bernard, A. Wojtanowski, L. Ghesquieres, Laurent Storme, S. Mur, Dyuti Sharma, et al.

► To cite this version:

Baptiste Teillet, F. Manœuvrier, Celine Rougraff, Capucine Besengez, L. Bernard, et al.. Intact cord resuscitation in newborns with congenital diaphragmatic hernia: insights from a lamb model.. *Frontiers in Pediatrics*, 2023, *Frontiers in Pediatrics*, 11, pp.1236556. 10.3389/fped.2023.1236556 . hal-04592000

HAL Id: hal-04592000

<https://hal.univ-lille.fr/hal-04592000>

Submitted on 29 May 2024

HAL is a multi-disciplinary open access archive for the deposit and dissemination of scientific research documents, whether they are published or not. The documents may come from teaching and research institutions in France or abroad, or from public or private research centers.

L'archive ouverte pluridisciplinaire **HAL**, est destinée au dépôt et à la diffusion de documents scientifiques de niveau recherche, publiés ou non, émanant des établissements d'enseignement et de recherche français ou étrangers, des laboratoires publics ou privés.



Distributed under a Creative Commons Attribution 4.0 International License



OPEN ACCESS

EDITED BY

Jerome Rambaud,
Armand-Trousseau Hospital, France

REVIEWED BY

Florian Kipfmüller,
University Hospital Bonn, Germany
Jonathan Michael Davis,
Tufts University, United States

*CORRESPONDENCE

Baptiste Teillet
✉ 95baptiste@live.fr;
✉ baptiste.teillet@chu-lille.fr

RECEIVED 07 June 2023

ACCEPTED 08 August 2023

PUBLISHED 06 September 2023

CITATION

Teillet B, Manœuvrier F, Rougraff C,
Besengez C, Bernard L, Wojtanowski A,
Ghesquieres L, Storme L, Mur S, Sharma D and
Le Duc K (2023) Intact cord resuscitation in
newborns with congenital diaphragmatic
hernia: insights from a lamb model.
Front. Pediatr. 11:1236556.
doi: 10.3389/fped.2023.1236556

COPYRIGHT

© 2023 Teillet, Manœuvrier, Rougraff,
Besengez, Bernard, Wojtanowski,
Ghesquieres, Storme, Mur, Sharma and
Le Duc. This is an open-access article
distributed under the terms of the
Creative Commons Attribution License
(CC BY). The use, distribution or
reproduction in other forums is
permitted, provided the original
author(s) and the copyright owner(s)
are credited and that the original
publication in this journal is cited,
in accordance with accepted
academic practice. No use, distribution
or reproduction is permitted which
does not comply with these terms.

Intact cord resuscitation in newborns with congenital diaphragmatic hernia: insights from a lamb model

Baptiste Teillet^{1,2*}, Florian Manœuvrier^{2,3}, Céline Rougraff^{2,4},
Capucine Besengez², Laure Bernard^{1,2}, Anne Wojtanowski⁵,
Louise Ghesquieres^{2,6}, Laurent Storme^{1,2,7}, Sébastien Mur^{1,2,7},
Dyuti Sharma^{2,4,7} and Kévin Le Duc^{1,2,7}

¹Department of Neonatology, Pôle Femme-Mère-Nouveau-Né, Hôpital Jeanne de Flandre, Centre Hospitalier Universitaire de Lille, Lille, France, ²ULR2694-METRICS: Évaluation des Technologies de Santé et des Pratiques Médicales, Axe Environnement Périnatal et Santé, Centre Hospitalier Universitaire de Lille, Lille, France, ³Department of Pediatrics, Centre Hospitalier Universitaire d'Amiens, Lille, France, ⁴Department of Pediatric Surgery, Jeanne de Flandre Hospital, Centre Hospitalier Universitaire de Lille, Lille, France, ⁵INSERM CIC-IT 1403, Maison Régionale de la Recherche Clinique, CHRU de Lille, France, ⁶Department of Obstetrics, Jeanne de Flandre Hospital, Centre Hospitalier Universitaire de Lille, Lille, France, ⁷Center for Rare Disease Congenital Diaphragmatic Hernia with the Support of Rare Disease Foundation (Fondation Maladies Rares), Jeanne de Flandre Hospital, Centre Hospitalier Universitaire de Lille, Lille, France

Introduction: Congenital diaphragmatic hernia (CDH) is a rare condition characterized by pulmonary hypoplasia, vascular dystrophy, and pulmonary hypertension at birth. Validation of the lamb model as an accurate representation of human CDH is essential to translating research findings into clinical practice and understanding disease mechanisms. This article emphasizes the importance of validating the lamb model to study CDH pathogenesis and develop innovative therapeutics.

Material and methods: At 78 days of gestation, the fetal lamb's left forelimb was exposed through a midline laparotomy and hysterotomy, and a supra diaphragmatic thoracotomy was performed to allow the digestive organs to ascend into the thoracic cavity. At 138 ± 3 days of gestation, lambs were delivered via a cesarean section; then, with umbilical cord intact during 1 hour, the lambs were mechanically ventilated with gentle ventilation in a pressure-controlled mode for 2 h.

Results: CDH lambs exhibited a lower left lung-to-body weight ratio of 5.3 (2.03), $p < 0.05$, and right lung-to-body weight ratio of 8.2 (3.1), $p < 0.05$. They reached lower Vt/kg (tidal volume per kg) during the course of the resuscitation period with 1.2 (0.7) ml/kg at 10 min and 3 (1.65) ml/kg at 60 min ($p < 0.05$). Compliance of the respiratory system was lower in CDH lambs with 0.5 (0.3) ml/cmH₂O at 60 min ($p < 0.05$) and 0.9 (0.26) ml/cmH₂O at 120 min ($p < 0.05$). Differences between pre- and postductal SpO₂ were higher with 15.1% (21.4%) at 20 min and 6.7% (14.5%) at 80 min ($p < 0.05$). CDH lambs had lower differences between inspired and expired oxygen fractions with 4.55% (6.84%) at 20 min and 6.72% (8.57%) at 60 min ($p < 0.05$). CDH lamb had lower left ventricle [2.73 (0.5) g/kg, $p < 0.05$] and lower right ventricle [0.69 (0.8), $p < 0.05$] to left ventricle ratio.

Discussion: CDH lambs had significantly lower tidal volume than control lambs due to lower compliance of the respiratory system and higher airway resistance. These respiratory changes are characteristic of CDH infants and are associated with higher mortality rates. CDH lambs also exhibited pulmonary hypertension, pulmonary hypoplasia, and left ventricle hypoplasia, consistent with observations

in human newborns. To conclude, our lamb model successfully provides a reliable representation of CDH and can be used to study its pathophysiology and potential interventions.

KEYWORDS

pulmonary hypoplasia, congenital diaphragmatic hernia (CDH), lamb model, pulmonary hypertension, respiratory–mechanics

1. Introduction

Congenital diaphragmatic hernia (CDH), a rare condition that affects one in 3,000 live births, is characterized by a diaphragmatic defect that allows digestive organs to herniate into the thoracic cavity; this results in abnormal lung development, which leads to pulmonary hypoplasia and pulmonary hypertension (PH) (1, 2). On autopsy, a decrease in pre-acinar airway branches is seen in both lungs, and there is a severe reduction in the number of alveoli (3). Despite advances in medical and surgical management, mortality and morbidity rates remain high, at approximately 30% worldwide (4–7). Patients with CDH present with severe respiratory insufficiency and PH at birth, and immediate cord clamping can cause decreased cardiac output and subsequent organ injury (3, 8). Standard neonatal CDH care is based on European consortium guidelines, with immediate intubation before the infant's first breath to avoid digestive distension and optimize ventilation (9). Given the need to improve our understanding of CDH pathogenesis and develop new treatment strategies, animal models play a crucial role in elucidating the underlying mechanisms and allowing us to explore potential interventions.

Lambs, considered the non-primate animal model closest to human physiology, are widely used in studies of congenital diseases and perinatal environments (10–13). Among the animal models used in CDH research, the lamb has emerged as a particularly valuable tool due to its anatomical and physiological similarities to humans (14). Similar to humans, lambs have a muscular diaphragm, allowing examination of diaphragmatic defects and their associated complications. Similar lung development and functions between lambs and humans also make the former an ideal model for studying the respiratory implications of CDH (15). However, despite its widespread use, the need to validate our lamb model to accurately represent human CDH remains paramount. Validating our lamb model is important for several reasons. First, it will ensure that knowledge generated through model studies can be confidently translated into human clinical settings. A robustly validated animal model allows researchers to explore novel therapeutic interventions, assess their safety and efficacy, and optimize treatment strategies for neonatal CDH. Second, validation will facilitate a better understanding of the mechanisms underlying the development of CDH, leading to improved diagnostic and prognostic indicators.

Herein, we tried to emphasize the importance of a clinically relevant lamb model of human CDH because doing so will enhance our understanding of CDH pathogenesis and advance therapeutic approaches, ultimately improving outcomes among

infants born with the disease. As the scientific community continues to explore the intricacies of CDH, validating the lamb model has emerged as a crucial step toward a better future for affected patients and their families.

Thus, our objective herein was to better explain pulmonary physiology during the birth in newborns with CDH and pulmonary hypoplasia and to validate our lamb model of this condition.

2. Materials and methods

2.1. Experimental model

All animal procedures and protocols (experimental research protocol no. 2017121218333678) were approved by the French Ministry of Agriculture (Ministère de l'Agriculture, de la pêche et de l'Alimentation) before the study was carried out in the Department of Experimental Research at Lille University (animal experimentation agreement number D59-35010). Pregnant Ile de France breed ewes were housed in individual pens starting a week before and throughout the procedure.

As previously described by our team, at approximately 78 days of gestation (i.e., during the pseudo-glandular phase of pulmonary development), pregnant ewes were administered general anesthesia induced by xylazine (Sédaxylan, CEVA Santé Animale, Bruxelles, Belgique) and maintained with isoflurane (Aerrane, Baxter, Maurepas, France) while breathing room air and oxygen after intubation. The fetal lamb's left forelimb was exposed through a midline laparotomy and hysterotomy (16–18). The fetal lamb was administered intramuscular buprenorphine (Bupaq, Virbac, France) and subcutaneous lidocaine (Xylocaïne Astrazeneca, Reuil-Malmaison) analgesia, and a supra diaphragmatic thoracotomy was performed to allow the digestive organs to ascend into the thoracic cavity. Afterward, the thoracic cavity was closed, and the amniotic fluid was replaced with physiological serum and amoxicillin before closing the ewe's abdomen. The ewe was kept under surveillance and given analgesia for 24 h after emergence from anesthesia. The ewe remained in the laboratory under daily animal technician supervision for about 2 months until the date for the intact cord fetal resuscitation protocol (19, 20).

2.2. Surgical procedure

At 138 ± 3 days of gestation, aseptic procedures were conducted under general anesthesia induced by xylazine

(Sédaxylan, CEVA Santé Animale) and maintained with isoflurane (Aerrane, Baxter, Maurepas, France) in a mixture of room air and oxygen after intubation. The fetal lamb's left lower limb was exteriorized through a midline laparotomy and hysterotomy of the pregnant ewe. Prior to the insertion of vascular polyvinyl catheters (4FR, Vygon Ecouen, France) into the aorta via femoral dissection, fetal analgesia was performed with nalbuphine (Nalbuphine, 10 mg IM), and fetal local anesthesia was performed with lidocaine (Lidocaine, 50 mg SC). These procedures aimed to measure aortic pressure at the bifurcation of the common umbilical artery of the abdominal aorta. The left femoral vein catheter was inserted 20 cm into the right atrium.

Catheter patency was maintained by a bolus of heparinized saline, 10 UI/ml (Heparin CHOAY, 5,000 UI, Sanofi-Aventis, Paris, France). At the end of the experimental procedure, animals were euthanized using T61 (Tanax, Intervet Beaucozé, France) at 3 ml/10 kg body weight for the ewe and 0.3 ml/kg for the lamb.

2.3. Delivery and ventilation

A heat lamp was positioned above the table to limit heat loss and lamb cooling. The lamb was dried and placed on warm clothes on a table above the ewe's hooves. Special care was taken to protect the cord from drying and to prevent its stretching, kinking, or compression. The sedated pregnant ewe was not administered an oxytocin injection throughout the resuscitation phase to prevent placental delivery. The ewe was sedated with isoflurane, and the neonatal lamb was resuscitated with the cord intact. Thus, the lamb was anesthetized and sedated and did not breathe spontaneously.

As shown in **Figure 1**, after pharyngeal suctioning, the lamb was intubated with a 4.5-mm cuffed endotracheal tube (Rüschelitt, Teleflex medical, Wayne, PA, USA). First, 30 s of sustained inflation at 30 cmH₂O was performed, after which the lamb was mechanically administered gentle ventilation (Infant Star 950, Covidien, Dublin, Ireland) with a monitor (SLE 2100, Malmesbury, Wiltshire, UK) in a pressure-controlled mode [positive end-expiratory pressure: 5 cmH₂O, peak inspiratory pressure (PIP): 24 cmH₂O, FR: 60/min, FiO₂: 1 = 100%] for 2 h. After shaving the right and left frontpaw, preductal and postductal SpO₂ sensors were used to continuously record blood oxygen saturation. Mechanical ventilation was adjusted to the target 40–60 mmHg PCO₂. If PCO₂ was >60 mmHg, inspiratory pressure was increased by 5 cmH₂O. If PCO₂ was >80 mmHg, inspiratory pressure was increased by 5 cmH₂O, and the respiratory rate was increased by 20 breaths per minute, only if the increase of respiratory rate allowed sufficient expiratory time on respiratory flow curves to avoid intrinsic PEEP and achieving appropriate tidal volume (TV). PEEP was not adjusted in our experimental protocol to avoid overdistension, as it has been shown that a lower level of PEEP results in better oxygenation (21). The SpO₂ target was between 92% and 99%. FiO₂ was adjusted every 5 min to achieve the target. We did not use any curare muscle relaxant during our

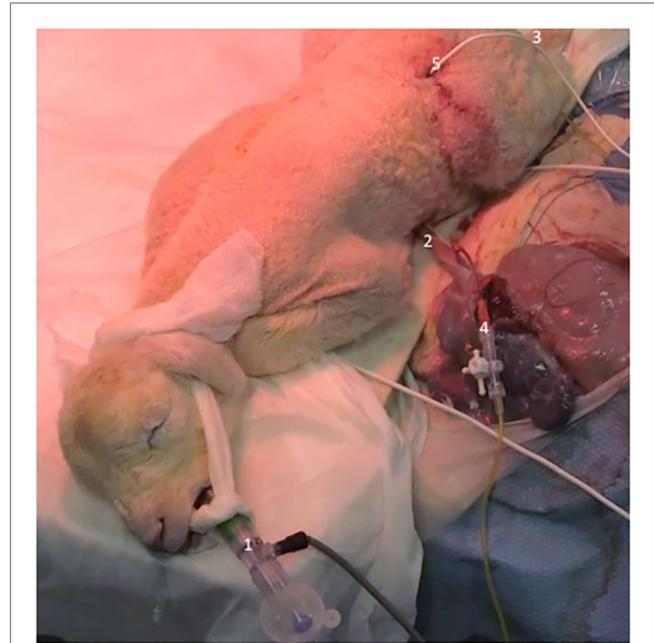

FIGURE 1

Intact cord resuscitation of a newborn lamb with tracheal intubation (1), umbilical cord (2), femoral catheter (3), umbilical venous catheter (4), and ultrasonic flow probe (5).

experimentation. Rectal temperature was recorded continuously throughout the resuscitation.

2.4. Respiratory assessment

Arterial blood samples were analyzed at 20 min intervals throughout the resuscitation process. Key respiratory parameters, including TV(per kg), airway pressures [positive end-expiratory pressure (PEEP); PIP], and lung compliance and resistance, were recorded at the beginning of ventilation and then every 10 min during the 2-h resuscitation period. Peripheral oxygen saturation levels were also recorded before and after ductus arteriosus. A ventilator (Infant Star 950, Covidien, Dublin, Ireland) with a monitor (SLE 2100) was used to estimate compliance and resistance of the respiratory system through the collection of pressure and airflow data. Herein, compliance (C) is the change in lung volume (ΔV) per unit change in transpulmonary pressure (ΔP) (compliance formula: $C = \Delta V / \Delta P$). Respiratory system resistance (R) was determined as pressure difference across the airways (ΔP) divided by the flow rate (Q) (resistance formula: $R = \Delta P / Q$). Digital filtering techniques were used to calculate variations in the data. The least-square estimation algorithm was then used to estimate lung compliance and resistance in real time.

2.5. Postmortem examination

Confirmation of the presence of a defect in the diaphragm and herniation of visceral organs was made through postmortem

examination. The lungs were weighed, and the results were expressed as a ratio to the body weight (i.e., wet lung-to-body weight ratio). We examined the wet-to-dry lung ratio to estimate the presence of lung edema after the 2-h resuscitation period. The weights of the total heart and left and right ventricles were measured. Both CDH and control lamb hearts were dissected systematically by the same individual. The left and right ventricles were dissected and weighed in a standard manner as previously described (22).

2.6. Statistical analysis

Variables were collected immediately before and after starting mechanical ventilation. All statistical analyses were conducted using SPSS version 24 (IBM Corporation, Armonk, NY, USA). Continuous variables are reported as mean \pm standard deviation after checking for distribution normality with the Shapiro–Wilk test. The nonparametric Friedman and Wilcoxon distribution-free tests were used to assess the significance of differences in respiratory and hemodynamic measures.

3. Results

3.1. Surgery

Sixteen pregnant ewes underwent surgery at approximately 78 days of gestation. Intrauterine fetal death before ventilation or preterm delivery occurred in three cases (18%). Among 16 fetuses with surgical creation of CDH, five (31%) had healed CDH and were included in the control lamb group. Five fetuses (31%) did not undergo the entire resuscitation process due to death or the inability to record appropriate data. Therefore, six lambs with CDH (37%) were subjected to a 2-h resuscitation period. Among the 19 control lambs, nine (47%) were subjected to a 2-h resuscitation period.

3.2. Respiratory function

The CDH lambs had higher respiratory system resistance during the first minutes of resuscitation [341 (105) vs. 228 (49) cmH₂O/L/s at 50 min ($p < 0.05$)]. As shown in **Figure 2**, lung compliance increased in both groups, although much less so in CDH lambs, and was significantly reduced after 2 h of resuscitation. We observed respiratory system compliance of 0.32 ± 0.14 ml/cmH₂O in CDH lambs and 0.64 ± 0.33 ml/cmH₂O in control lambs at 20 min ($p < 0.05$), 0.51 ± 0.26 vs. 1.12 (0.6) ml/cmH₂O at 60 min ($p < 0.05$), 0.73 ± 0.2 vs. 1.1 ± 0.38 ml/cmH₂O at 80 min ($p = 0.5$), and 0.9 ± 0.26 vs. 1.1 ± 0.375 ml/cmH₂O at 120 min ($p < 0.05$).

CDH lambs also exhibit significantly lower preductal saturation, with $43 \pm 12.5\%$ vs. $67.5 \pm 16.6\%$ at baseline ($p < 0.05$), $58 \pm 18.6\%$ vs. $88.6 \pm 12\%$ at 20 min, and $63.2 \pm 32\%$ vs. $88.7 \pm 12.8\%$ at 60 min (**Figure 3**). As shown in **Figure 4**, CDH lambs reached significantly lower Vt/kg throughout resuscitation, with 0.87 ± 0.5 vs. 2 ± 1.02 ml/kg at baseline, 1.4 ± 0.9 vs. 2.9 ± 1.2 ml/kg at 20 min, and 3.1 ± 1.8 vs. 5.4 ± 1.6 ml/kg at 60 min (all p 's < 0.05). As can be seen in **Figure 5**, there were no significant differences in the respiratory rate during our experiment. Unlike control lambs, there was no significant improvement in TV before 30 min of resuscitation in CDH lambs. At the end of the 2 h of ventilation, CDH lambs reached a similar Vt/kg at the price of greater mean ventilation pressure (14.9 ± 3.9 vs. 11.89 ± 1.9 cmH₂O; $p < 0.05$). CDH lambs showed a lower pH level at the end of resuscitation [7.12 (0.1) vs. 7.28 (0.15); $p < 0.05$].

As shown in **Figure 6**, CDH lambs exhibited a higher saturation differential at 20 ($15.1 \pm 21.4\%$ vs. $3.78 \pm 6.48\%$), 60 ($11.07 \pm 15.1\%$ vs. $3.94 \pm 7.68\%$), and 80 min of resuscitation ($6.7 \pm 14.5\%$ vs. $1.2 \pm 2.05\%$) (all, p 's < 0.05). CDH lambs exhibited significantly less difference between inspiratory and expiratory oxygen fractions, $1.1 \pm 4.2\%$ vs. $5.97 \pm 21.8\%$ at 5 min; $4.55 \pm 6.84\%$ vs. $12.58 \pm 9.76\%$ at 20 min, and $6.72 \pm 8.57\%$ vs. $11.6 \pm 8.98\%$ at 60 min (all p 's < 0.05).





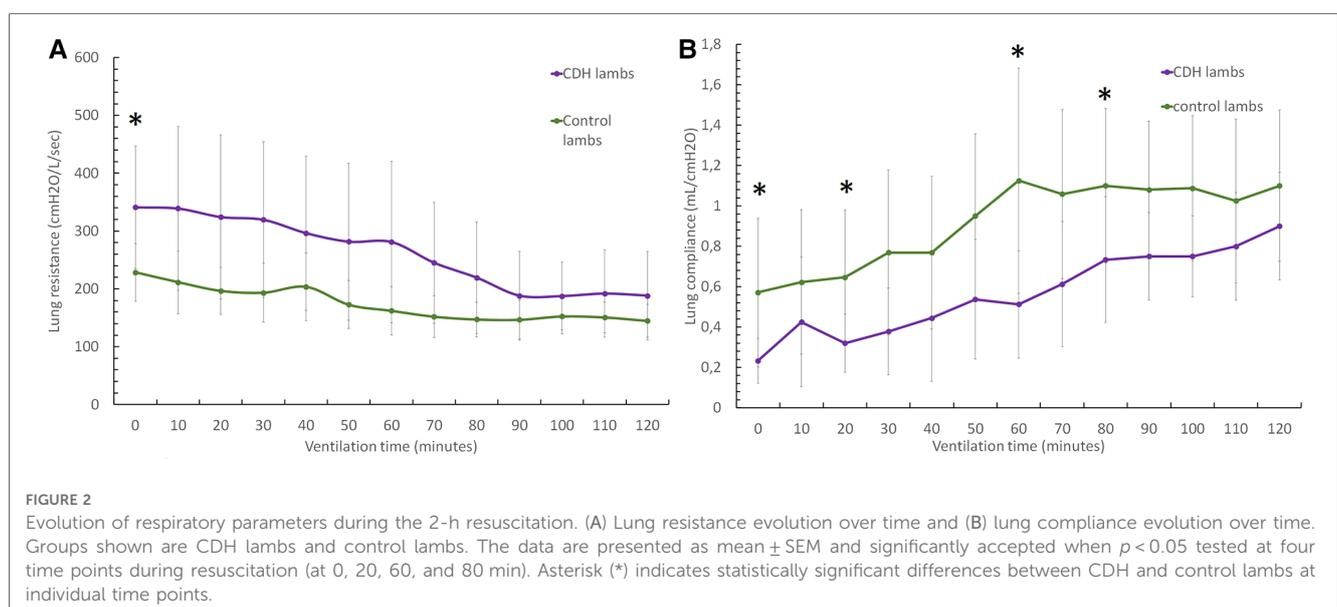

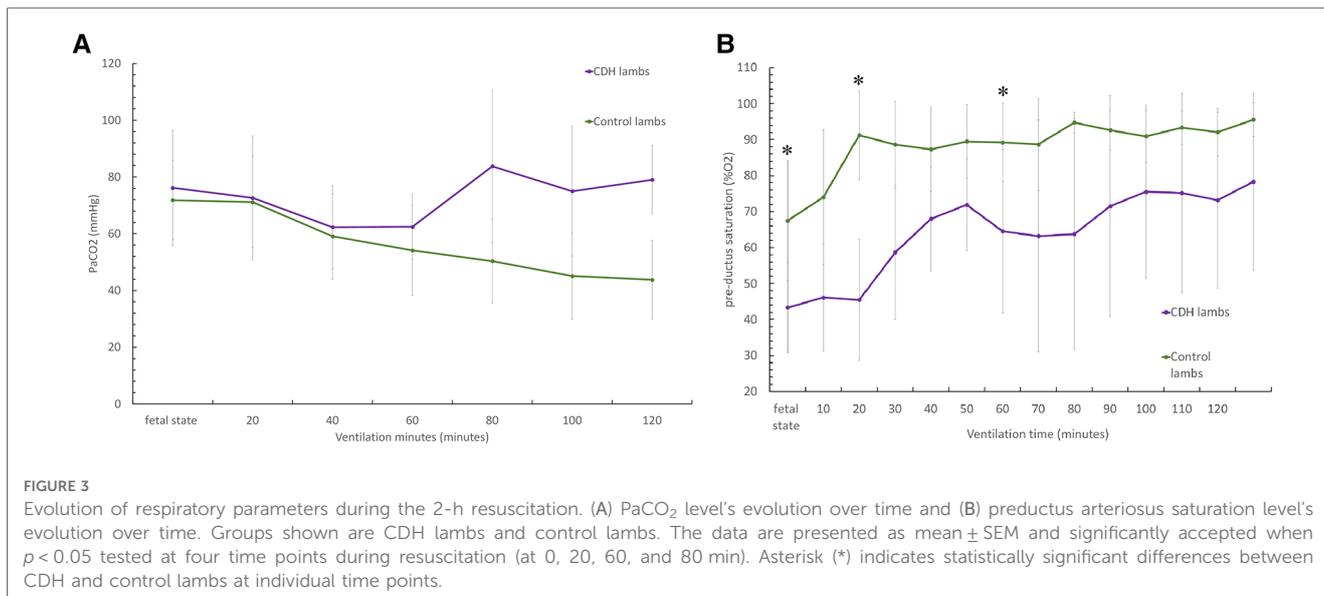

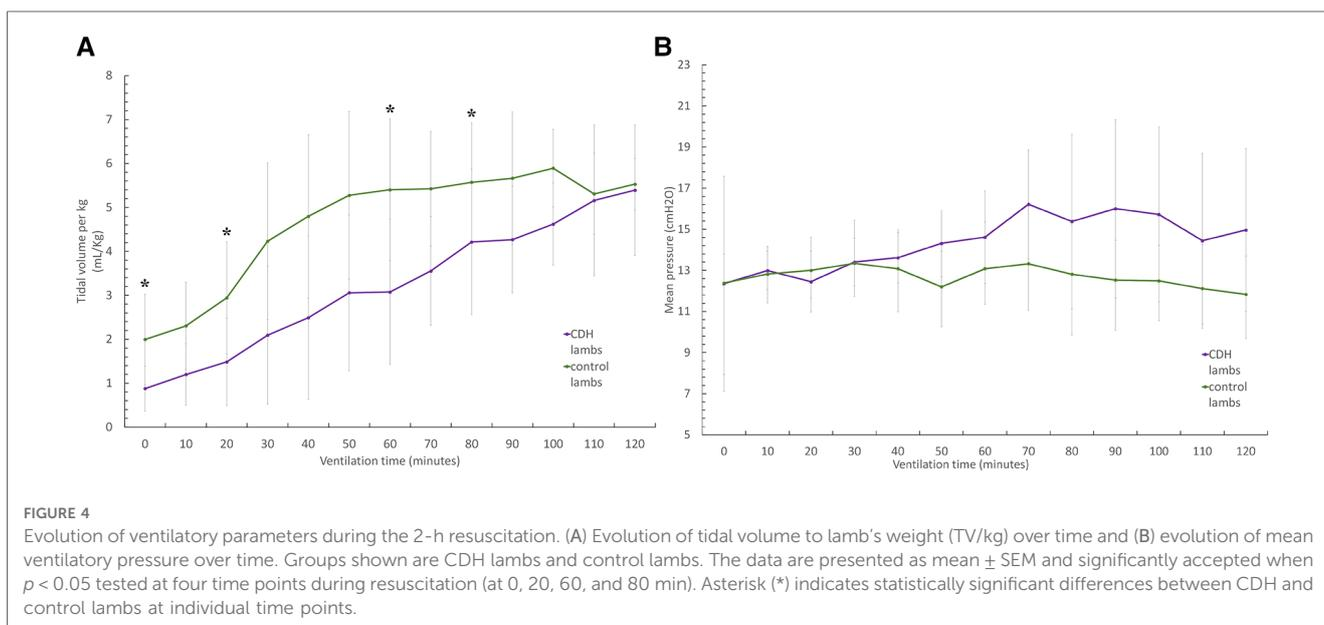

3.3. Postmortem examination

Fifteen lambs were confirmed to have a diaphragmatic defect that included the stomach, small intestine, and, in some cases, the liver and spleen. It is crucial to emphasize that our analysis only included animals with clearly documented herniation in the left chest during an autopsy.

Compared with the control lambs, CDH lambs exhibited a significant reduction in the left wet lung-to-body weight ratio (5.3 ± 2.03 vs. 13.7 ± 2 g/kg; $p < 0.05$) and right wet lung-to-body weight ratio (8.2 ± 3.1 vs. 19.8 ± 3.1 g/kg; $p < 0.05$) (Table 1). In addition, as shown in Figure 7, the weight of the left heart of CDH lambs, based on lamb's weight, was significantly reduced (2.5 ± 0.5 vs. 3.5 ± 0.3 g/kg; $p < 0.05$) as was the right ventricle to left ventricle mass ratio (0.69 ± 0.8 vs. 0.52 ± 0.06 g/kg; $p < 0.05$).

4. Discussion

In this study, we successfully validated our lamb CDH model for studying neonatal adaptation to extrauterine life. CDH lambs exhibited significant differences in TV during most of the resuscitation period due to lower lung compliance and higher airway resistance, which reached the levels of control lambs at the end of resuscitation. This is consistent with previous observations that functional residual capacity and Vt recruitment are significantly slower in CDH lungs and that gas exchange improved more slowly in CDH lambs (23, 24). This lower respiratory system compliance, which is typical of infants with CDH, is associated with higher morbidity and mortality (25). To prevent any potential bias in our study, we intentionally avoided using a curare muscle relaxant during the experimentation. This

decision was based on previous research indicating that curare administration can lead to compliance changes and increased mortality in infants with CDH (26, 27).

Lung changes in CDH include decreased terminal branching of the bronchioles, leading to acinar hypoplasia with fewer alveoli, reduced gas exchange area, and increased interstitial tissue (28, 29). We can hypothesize that alveolar recruitment would eventually have matched ventilation and perfusion after prolonged ventilation.

In addition, our animal model exhibits significant loss, and there are two potential explanations for this. First, the severity of the lung hypoplasia in some CDH lambs resulted in maladaptation to extrauterine life and severe hypoxia. Second, this model has inherent mortality, with a reported perioperative mortality rate between 30% and 50% in the literature (15). Third, placements of catheters through the umbilical cord and ultrasound probe around the umbilical artery have been

associated with death or failure to obtain accurate data throughout the experiment. Nevertheless, these findings are consistent with previous reports regarding the difficulty of this model and mimic the severity of the disease (15, 30).

TABLE 1 Necropsy's examination record (values represent medians and interquartiles).

	Control lambs (n = 9)	CDH lambs (n = 6)	p (< 0.05)
Left ventricle to lamb's weight (g/kg)	3.5 (0.3)	2.57 (0.5)	0.04
Right ventricle to lamb's weight (g/kg)	1.85 (0.2)	1.76 (0.4)	0.53
Heart mass to lamb's weight (g/kg)	12.1 (9.7)	6.4 (1.05)	0.53
Left lung mass to lamb's weight (g/kg)	13.7 (2)	5.3 (2.03)	0.003
Right lung mass to lamb's weight (g/kg)	19.8 (3.1)	8.2 (3.1)	0.005

Bold values indicate significant data, p < 0.05.

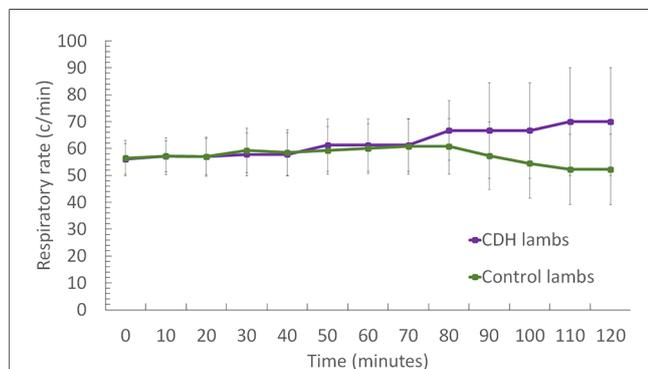

FIGURE 5 Evolution of respiratory rate during the 2-h resuscitation. Groups shown are CDH lambs and control lambs. The data are presented as median ± SEM and significance accepted when p < 0.05 tested at four time points during resuscitation (0, 20, 60, and 80 min). Asterisk (*) indicated significant differences between CDH and control lambs at individual time points.

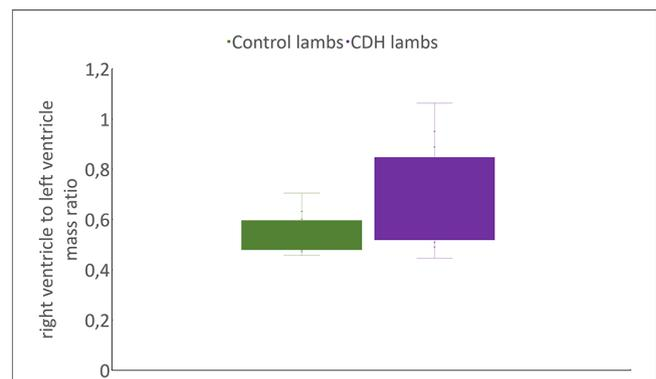

FIGURE 7 Comparison of RV/LV mass based on lamb's weight ratio between CDH and control lambs. RV, right ventricle; LV, left ventricle.

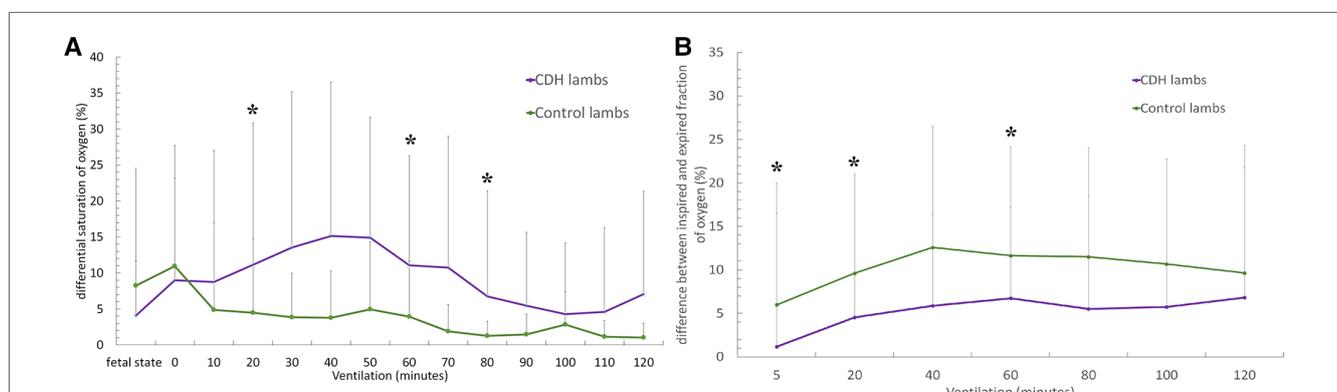

FIGURE 6 (A) Evolution of the difference between productus and postductus arteriosus oxygen saturation levels during the two hours resuscitation. (B) Evolution of the difference between inspired and expired fractions of oxygen. Groups shown are CDH lambs and control lambs. The data are presented as mean ± SEM and significantly accepted when p < 0.05 tested at four time points during resuscitation (at 0, 20, 60, and 80 min). Asterisk (*) indicates statistically significant differences between CDH and control lambs at individual time points.

Arterial blood gas status during the transition to extrauterine life is a crucial prognostic factor of long-term survival. Herein, we observed that CDH lambs required high levels of oxygen (FiO_2) and carbon dioxide (PaCO_2). CDH lambs also demonstrated higher levels of differential oxygen saturation, suggesting higher pulmonary vascular resistance (PVR) and a greater right-to-left shunt through the ductus arteriosus. This differential was initially lower in CDH lambs because of lower preductus arteriosus oxygen saturation during the initial minutes of resuscitation. The disparity in the fraction of oxygen extracted from the lungs of CDH and control lambs cannot be entirely attributed to the reduced oxygen consumption of the former. This suggests reduced perfusion of the pulmonary vessels caused by high PVR, which is essential for efficient gas exchange. We also observed lower pH in lambs with CDH, which is known to increase PVR and worsen adaptation to extrauterine life (31–33). In CDH, a reduced pulmonary vascular cross-sectional area combined with extensive hypermuscularization and neomuscularization of distal pulmonary vessels leads to higher resistance within peripheral pulmonary vessels, resulting in persistent PH (PPHN) of the newborn (8, 22, 34). In addition, altered vasoreactivity may contribute to a reversible component of PPHN due to an imbalance of autonomic innervation, impairment of endothelium-dependent relaxation, and an imbalance between vasoconstrictor and vasodilator mediators (35–37).

Herein, we successfully modeled the pulmonary hypoplasia observed in newborns with CDH (38). This model included both the right and left lungs, providing a comprehensive representation of the disease. We also discovered notable left ventricular hypoplasia evidenced by a significantly lower ratio of right to left ventricle mass in relation to the lamb weight. This finding aligns with previous reports of left ventricular hypoplasia and cardiac dysfunction in human newborns with CDH (39, 40). Moreover, our investigation revealed no differences in the lung wet/dry ratios following the 2-h resuscitation. This underscores the advantages of our gentle ventilation strategy, which is consistent with human neonatal care (9). These results emphasize the translational relevance of our lamb model, which accurately recapitulates key aspects of CDH pathophysiology and demonstrates the potential benefits of our approach to respiratory support (39).

This animal model indeed already exists in the literature; however, it remains necessary to validate our model of diaphragmatic hernia. Moreover, to our knowledge, this is the first study to investigate the pulmonary function of newborns with a diaphragmatic hernia in the context of intact cord resuscitation. The lamb model has been used extensively to study congenital diseases such as CDH. Our results are consistent with several studies showing that lamb models exhibit the main features of the CDH. Kashyap et al. showed that lambs with CDH have small, noncompliant lungs, poor cerebral oxygenation, and respiratory acidosis, reproducing the clinical features of infants with CDH (41). DeKoninck et al. then showed that tracheal occlusion (i.e., the fetoscopic endoluminal tracheal occlusion or FETO procedure) increases lung size and

pulmonary blood flow (23). Similarly, Bhatt et al. showed that delaying cord clamping after the beginning of ventilation improves cardiovascular function at birth in preterm lambs (42). These studies have led randomized clinical FETO trials to treat severe CDH in the human fetus (43), highlighting the importance of validating lamb models in the laboratory, using high-quality empirical tests, for facilitating innovative management of patients with CDH.

In our laboratory, animal experiments have led to the implementation of human clinical trials, including the study of the Efficacy of Intact Cord Resuscitation Compared to Immediate Cord Clamping on Cardiorespiratory Adaptation at Birth in Infants with Isolated Congenital Diaphragmatic Hernia (CHIC) (19, 20). However, these experiences have raised numerous questions regarding this resuscitation technique, underscoring the need to refine and validate our model to address them.

Our study has some limitations. Some of our lambs exhibited spontaneous healing during gestation, with no evidence of diaphragmatic hernia found during necropsy as shown in other studies (44). This healing process can be attributed to various factors. First, the fetus has a remarkable healing capacity due to the presence of high concentrations of growth factors, including TGF-beta and interleukin-10. Studies by Longaker et al. have demonstrated that lambs can heal diaphragmatic wounds during gestation (45, 46). Second, it is possible that during the closure of the thoracic wall and the reintegration of the fetus into the womb, there is an application of thoracic pressure, which helps reduce the occurrence of diaphragmatic hernia. Furthermore, the liver was not always elevated in the thoracic area to prevent perioperative deaths due to liver injury or the creation of an extremely severe hernia. Finally, it may be beneficial to remove a portion of the diaphragm rather than just a section to ensure a more accurate and appropriate model.

In conclusion, by validating our lamb model as an effective tool for studying CDH, we contribute to the growing evidence supporting its use in research and therapeutic development. Furthermore, our findings suggest that the lamb model may serve as a valuable resource for investigating the underlying mechanisms of CDH and evaluating potential interventions to improve clinical outcomes in affected infants. Based on these findings, our group will use this model to study the relevance of intact cord resuscitation and its optimal setting to further improve neonatal CDH outcomes.

Data availability statement

The raw data supporting the conclusions of this article will be made available by the authors, without undue reservation.

Ethics statement

The study was conducted according to the guidelines of the Declaration of Helsinki and approved by the French Ministry of Agriculture (Ministère de l'Agriculture, de la Pêche et de

l'Alimentation; animal experimentation agreement number D5935010). The study was conducted in accordance with local legislation and institutional requirements.

Author contributions

Conceptualization: KLD, LS, DS, LG, FM, CR, and BT. Methodology: KLD, LS, DS, LG, FM, CR, and BT. Database collection and organization: CB, BT, FM, CR, and LB. Validation: KLD, LS, and DS. Statistical analysis: WA. Writing—original draft preparation: BT. Writing—review and editing: KLD, LS, BT, and DS. Review and editing: KLD, LS, BT, and DS. Supervision: KLD. Project administration and funding acquisition: KLD and DS. All authors contributed to the article and approved the submitted version.

Funding

This research was funded by the Rare Disease Foundation (Fondation Maladies Rares) (grant number FONDATION_LAM-RD_201802).

References

- Lally KP. Congenital diaphragmatic hernia. *Curr Opin Pediatr.* (2002) 14 (4):486–90. doi: 10.1097/00008480-200208000-00022
- Greer JJ. Current concepts on the pathogenesis and etiology of congenital diaphragmatic hernia. *Respir Physiol Neurobiol.* (2013) 189(2):232–40. doi: 10.1016/j.resp.2013.04.015
- Keller RL. Antenatal and postnatal lung and vascular anatomic and functional studies in congenital diaphragmatic hernia: implications for clinical management. *Am J Med Genet C Semin Med Genet.* (2007) 145C(2):184–200. doi: 10.1002/ajmg.c.30130
- Flemmer AW, Thio M, Wallace MJ, Lee K, Kitchen MJ, Kerr L, et al. Lung hypoplasia in newborn rabbits with a diaphragmatic hernia affects pulmonary ventilation but not perfusion. *Pediatr Res.* (2017) 82(3):536–43. doi: 10.1038/pr.2017.91
- Jani J, Nicolaides KH, Keller RL, Benachi A, Peralta CFA, Favre R, et al. Observed to expected lung area to head circumference ratio in the prediction of survival in fetuses with isolated diaphragmatic hernia. *Ultrasound Obstet Gynecol.* (2007) 30 (1):67–71. doi: 10.1002/uog.4052
- Cannie M, Jani JC, De Keyzer F, Devlieger R, Van Schoubroeck D, Witters I, et al. Fetal body volume: use at MR imaging to quantify relative lung volume in fetuses suspected of having pulmonary hypoplasia. *Radiology.* (2006) 241(3):847–53. doi: 10.1148/radiol.2413051228
- Cannie M, Jani J, Meerschaert J, Allegaert K, Done' E, Marchal G, et al. Prenatal prediction of survival in isolated diaphragmatic hernia using observed to expected total fetal lung volume determined by magnetic resonance imaging based on either gestational age or fetal body volume. *Ultrasound Obstet Gynecol.* (2008) 32 (5):633–9. doi: 10.1002/uog.6139
- Gupta VS, Harting MT. Congenital diaphragmatic hernia-associated pulmonary hypertension. *Semin Perinatol.* (2020) 44(1):151167. doi: 10.1053/j.semperi.2019.07.006
- Snoek KG, Reiss IKM, Greenough A, Capolupo I, Urlesberger B, Wessel L, et al. Standardized postnatal management of infants with congenital diaphragmatic hernia in Europe: the CDH EURO consortium consensus—2015 update. *Neonatology.* (2016) 110(1):66–74. doi: 10.1159/000442210
- Lewis NA, Holm BA, Swartz D, Sokolowski J, Rossman J, Glick PL. Antenatal vitamin A decreases ventilation-induced lung injury in the lamb model of congenital diaphragmatic hernia. *Asian J Surg.* (2006) 29(3):193–7. doi: 10.1016/S1015-9584(09)60086-5
- Jelin EB, Etemadi M, Encinas J, Schecter SC, Chapin C, Wu J, et al. Dynamic tracheal occlusion improves lung morphometrics and function in the fetal lamb model of congenital diaphragmatic hernia. *J Pediatr Surg.* (2011) 46(6):1150–7. doi: 10.1016/j.jpedsurg.2011.03.049
- Larson AC, Didier R, Daszewska-Smith G, Chang J, Sridharan A, Agarwal D, et al. The fetal lamb model of congenital diaphragmatic hernia shows altered cerebral perfusion using contrast enhanced ultrasound. *J Pediatr Surg.* (2022) 57 (6):991–8. doi: 10.1016/j.jpedsurg.2022.02.006
- Garabedian C, Aubry E, Sharma D, Bleu G, Clermont-Hama Y, Ghesquière L, et al. Exploring fetal response to acidosis in ewes: choosing an adequate experimental model. *J Gynecol Obstet Hum Reprod.* (2018) 47(8):397–403. doi: 10.1016/j.jogoh.2018.04.007
- Hooper SB, Te Pas AB, Polglase GR, Wyckoff M. Animal models in neonatal resuscitation research: what can they teach US? *Semin Fetal Neonatal Med.* (2018) 23(5):300–5. doi: 10.1016/j.siny.2018.07.002
- Wilcox DT, Irish MS, Holm BA, Glick PL. Animal models in congenital diaphragmatic hernia. *Clin Perinatol.* (1996) 23(4):813–22. doi: 10.1016/S0095-5108 (18)30211-2
- Sharma D, Aubry E, Ouk T, Houeijeh A, Houfflin-Debarge V, Besson R, et al. Effects of eicosapentaenoic acid (EPA) and docosahexaenoic acid (DHA) on fetal pulmonary circulation: an experimental study in fetal lambs. *Nutrients.* (2017) 9(7): E761. doi: 10.3390/nu9070761
- Houeijeh A, Aubry E, Coridon H, Moutagne K, Sfeir R, Deruelle P, et al. Effects of n-3 polyunsaturated fatty acids in the fetal pulmonary circulation. *Crit Care Med.* (2011) 39(6):1431–8. doi: 10.1097/CCM.0b013e31821204fb
- Aubry E, Fayoux P, Jani J, Deprest J, Deruelle P, Houfflin-Debarge V, et al. Tracheal occlusion alters pulmonary circulation in the fetal lamb with normally developing lungs. *J Pediatr Surg.* (2013) 48(3):481–7. doi: 10.1016/j.jpedsurg.2012.08.024
- Le Duc K, Mur S, Rakza T, Boukhris MR, Rousset C, Vaast P, et al. Efficacy of intact cord resuscitation compared to immediate cord clamping on cardiorespiratory adaptation at birth in infants with isolated congenital diaphragmatic hernia (CHIC). *Child Basel Switz.* (2021) 8(5):339. doi: 10.3390/children8050339
- Le Duc K, Aubry E, Mur S, Besengez C, Garabedian C, De Jonckheere J, et al. Changes in umbilico-placental circulation during prolonged intact cord resuscitation in a lamb model. *Child Basel Switz.* (2021) 8(5):337. doi: 10.3390/children8050337
- Guevorkian D, Mur S, Cavatorta E, Pognon L, Rakza T, Storme L. Lower distending pressure improves respiratory mechanics in congenital diaphragmatic hernia complicated by persistent pulmonary hypertension. *J Pediatr.* (2018) 200:38–43. doi: 10.1016/j.jpeds.2018.04.027
- Karamanoukian HL, Glick PL, Wilcox DT, O'Toole SJ, Rossman JE, Azizkhan RG. Pathophysiology of congenital diaphragmatic hernia. XI: anatomic and biochemical characterization of the heart in the fetal lamb CDH model. *J Pediatr Surg.* (1995) 30(7):925–8; discussion 929. doi: 10.1016/0022-3468(95)90314-3

Acknowledgments

The authors thank Thomas Hubert, Arnold Dive, Michel Pottier, Martin Fourdrinier, and Frank Stevdrart, animal caregivers of the DHURE Lille North of France, for their veterinary care and assistance for sheep anesthesiology and surgery.

Conflict of interest

The authors declare that the research was conducted in the absence of any commercial or financial relationships that could be construed as a potential conflict of interest.

Publisher's note

All claims expressed in this article are solely those of the authors and do not necessarily represent those of their affiliated organizations, or those of the publisher, the editors and the reviewers. Any product that may be evaluated in this article, or claim that may be made by its manufacturer, is not guaranteed or endorsed by the publisher.

23. DeKoninck PLJ, Crossley KJ, Kashyap AJ, Skinner SM, Thio M, Rodgers KA, et al. Effects of tracheal occlusion on the neonatal cardiopulmonary transition in an ovine model of diaphragmatic hernia. *Arch Dis Child Fetal Neonatal Ed.* (2019) 104(6):F609–16. doi: 10.1136/archdischild-2018-316047
24. Bratu I, Flageole H, Laberge JM, Kovacs L, Faucher D, Piedboeuf B. Lung function in lambs with diaphragmatic hernia after reversible fetal tracheal occlusion. *J Pediatr Surg.* (2004) 39(10):1524–31. doi: 10.1016/j.jpedsurg.2004.06.024
25. Kavvadia V, Greenough A, Laubscher B, Dimitriou G, Davenport M, Nicolaides KH. Perioperative assessment of respiratory compliance and lung volume in infants with congenital diaphragmatic hernia: prediction of outcome. *J Pediatr Surg.* (1997) 32(12):1665–9. doi: 10.1016/S0022-3468(97)90502-9
26. Murthy V, D'Costa W, Nicolaides K, Davenport M, Fox G, Milner AD, et al. Neuromuscular blockade and lung function during resuscitation of infants with congenital diaphragmatic hernia. *Neonatology.* (2012) 103(2):112–7. doi: 10.1159/000342332
27. Weems MF, Grover TR, Seabrook R, DiGeronimo R, Gien J, Keene S, et al. Analgesia, sedation, and neuromuscular blockade in infants with congenital diaphragmatic hernia. *Am J Perinatol.* (2023) 40(4):415–23. doi: 10.1055/s-0041-1729877
28. George DK, Cooney TP, Chiu BK, Thurlbeck WM. Hypoplasia and immaturity of the terminal lung unit (acinus) in congenital diaphragmatic hernia. *Am Rev Respir Dis.* (1987) 136(4):947–50. doi: 10.1164/ajrccm/136.4.947
29. Pierro M, Thébaud B. Understanding and treating pulmonary hypertension in congenital diaphragmatic hernia. *Semin Fetal Neonatal Med.* (2014) 19(6):357–63. doi: 10.1016/j.siny.2014.09.008
30. Jiménez JA, Eixarch E, DeKoninck P, Bennini JR, Devlieger R, Peralta CF, et al. Balloon removal after fetoscopic endoluminal tracheal occlusion for congenital diaphragmatic hernia. *Am J Obstet Gynecol.* (2017) 217(1):78.e1–11. doi: 10.1016/j.ajog.2017.02.041
31. Fuloria M, Aschner JL. Persistent pulmonary hypertension of the newborn. *Semin Fetal Neonatal Med.* (2017) 22(4):220–6. doi: 10.1016/j.siny.2017.03.004
32. Walsh-Sukys MC, Tyson JE, Wright LL, Bauer CR, Korones SB, Stevenson DK, et al. Persistent pulmonary hypertension of the newborn in the era before nitric oxide: practice variation and outcomes. *Pediatrics.* (2000) 105(1 Pt 1):14–20. doi: 10.1542/peds.105.1.14
33. Malik AB, Mewmark JM. Adrenergic mechanisms and the pulmonary vascular response to respiratory acidosis. *Respir Int Rev Thorac Dis.* (1976) 33(3):179–87. doi: 10.1159/000193732
34. O'Toole SJ, Irish MS, Holm BA, Glick PL. Pulmonary vascular abnormalities in congenital diaphragmatic hernia. *Clin Perinatol.* (1996) 23(4):781–94. doi: 10.1016/S0095-5108(18)30209-4
35. Lath NR, Galambos C, Rocha AB, Malek M, Gittes GK, Potoka DA. Defective pulmonary innervation and autonomic imbalance in congenital diaphragmatic hernia. *Am J Physiol Lung Cell Mol Physiol.* (2012) 302(4):L390–398. doi: 10.1152/ajplung.00275.2011
36. Schmidt AF, Rojas-Moscoso JA, Gonçalves FLL, Gallindo RM, Mónica FZ, Antunes E, et al. Increased contractility and impaired relaxation of the left pulmonary artery in a rabbit model of congenital diaphragmatic hernia. *Pediatr Surg Int.* (2013) 29(5):489–94. doi: 10.1007/s00383-012-3238-8
37. Shinkai T, Shima H, Solari V, Puri P. Expression of vasoactive mediators during mechanical ventilation in nitrofen-induced diaphragmatic hernia in rats. *Pediatr Surg Int.* (2005) 21(3):143–7. doi: 10.1007/s00383-004-1310-8
38. Chinoy MR. Pulmonary hypoplasia and congenital diaphragmatic hernia: advances in the pathogenetics and regulation of lung development. *J Surg Res.* (2002) 106(1):209–23. doi: 10.1006/jsre.2002.6390
39. Patel N, Massolo AC, Kipfmüller F. Congenital diaphragmatic hernia-associated cardiac dysfunction. *Semin Perinatol.* (2020) 44(1):151168. doi: 10.1053/j.semperi.2019.07.007
40. Siebert JR, Haas JE, Beckwith JB. Left ventricular hypoplasia in congenital diaphragmatic hernia. *J Pediatr Surg.* (1984) 19(5):567–71. doi: 10.1016/S0022-3468(84)80105-0
41. Kashyap AJ, Crossley KJ, DeKoninck PLJ, Rodgers KA, Thio M, Skinner SM, et al. Neonatal cardiopulmonary transition in an ovine model of congenital diaphragmatic hernia. *Arch Dis Child Fetal Neonatal Ed.* (2019) 104(6):F617–23. doi: 10.1136/archdischild-2018-316045
42. Bhatt S, Alison BJ, Wallace EM, Crossley KJ, Gill AW, Kluckow M, et al. Delaying cord clamping until ventilation onset improves cardiovascular function at birth in preterm lambs. *J Physiol.* (2013) 591(8):2113–26. doi: 10.1113/jphysiol.2012.250084
43. Deprest JA, Nicolaides KH, Benachi A, Gratacos E, Ryan G, Persico N, et al. Randomized trial of fetal surgery for severe left diaphragmatic hernia. *N Engl J Med.* (2021) 385(2):107–18. doi: 10.1056/NEJMoa2027030
44. Basurto D, Sananès N, Bleeser T, Valenzuela I, De Leon N, Joyeux L, et al. Safety and efficacy of smart tracheal occlusion device in diaphragmatic hernia lamb model. *Ultrasound Obstet Gynecol.* (2021) 57(1):105–12. doi: 10.1002/uog.23135
45. Longaker MT, Whitby DJ, Jennings RW, Duncan BW, Ferguson MW, Harrison MR, et al. Fetal diaphragmatic wounds heal with scar formation. *J Surg Res.* (1991) 50(4):375–85. doi: 10.1016/0022-4804(91)90206-2
46. Larson BJ, Longaker MT, Lorenz HP. Scarless fetal wound healing: a basic science review. *Plast Reconstr Surg.* (2010) 126(4):1172–80. doi: 10.1097/PRS.0b013e3181eae781